

SHOULDER & UPPER LIMB DIAGRAMS

CHAPTER 5

BIOLOGY 2

SHOULDER GIRDLE

1

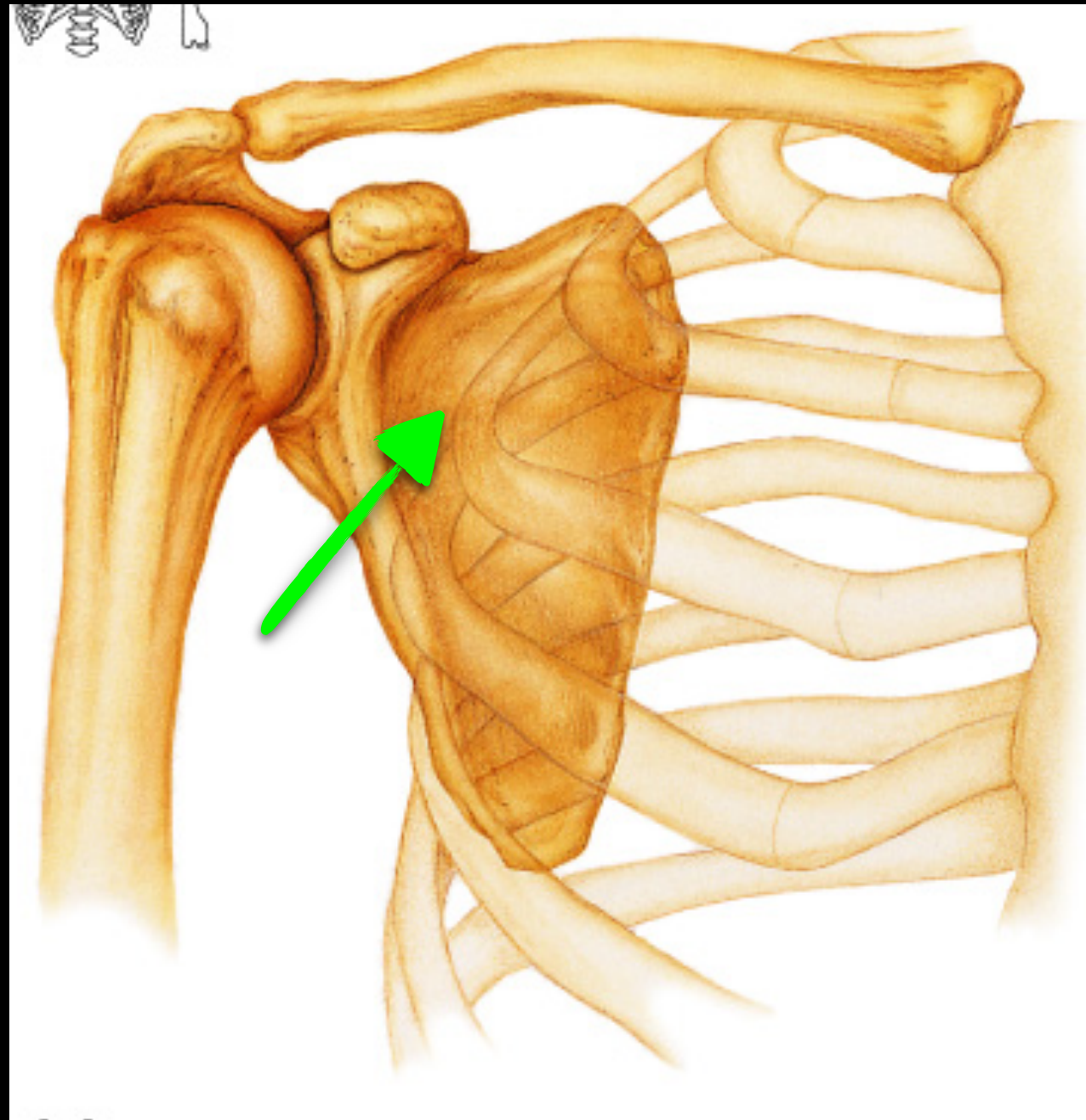

SHOULDER GIRDLE

2



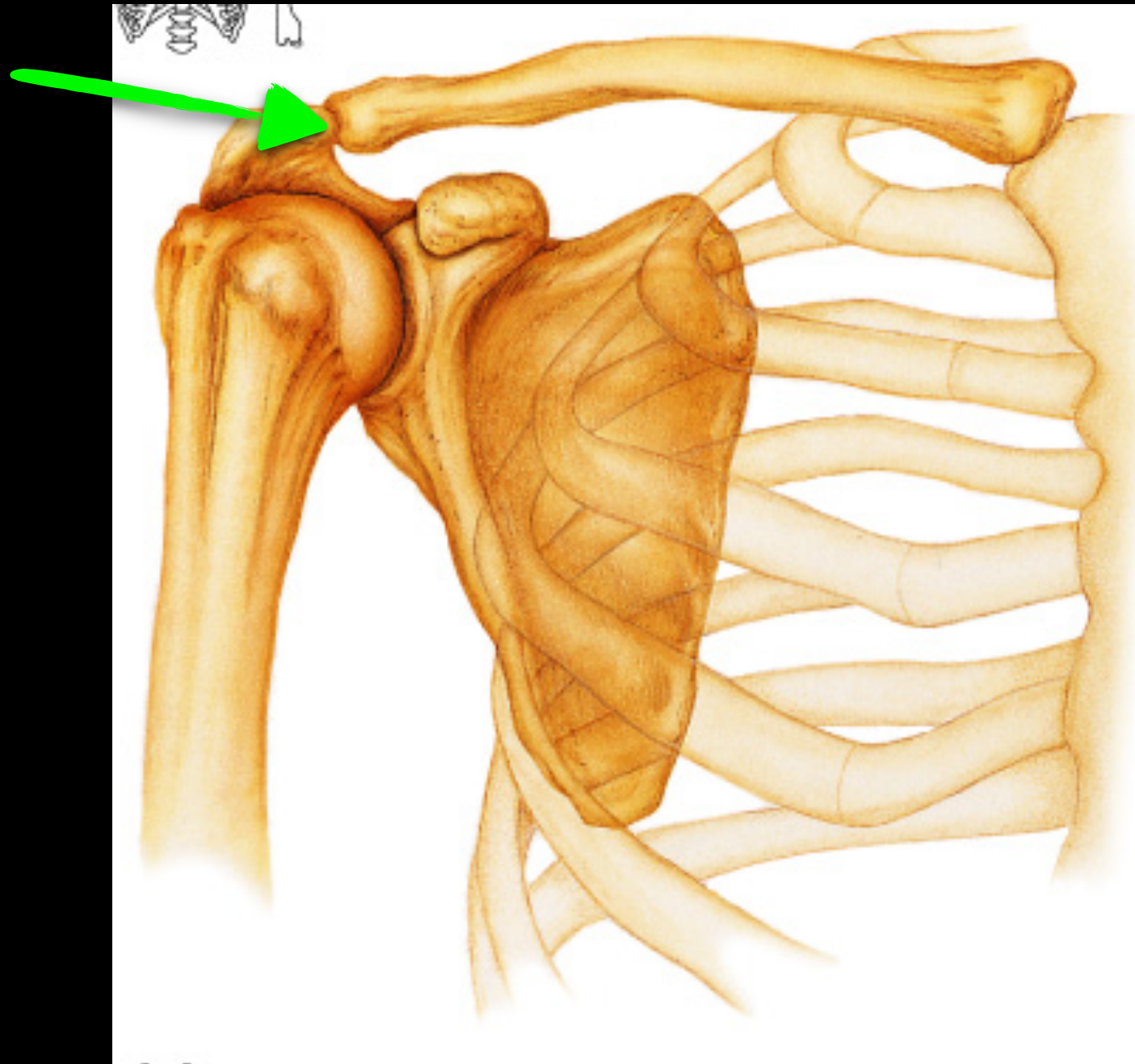

SHOULDER GIRDLE



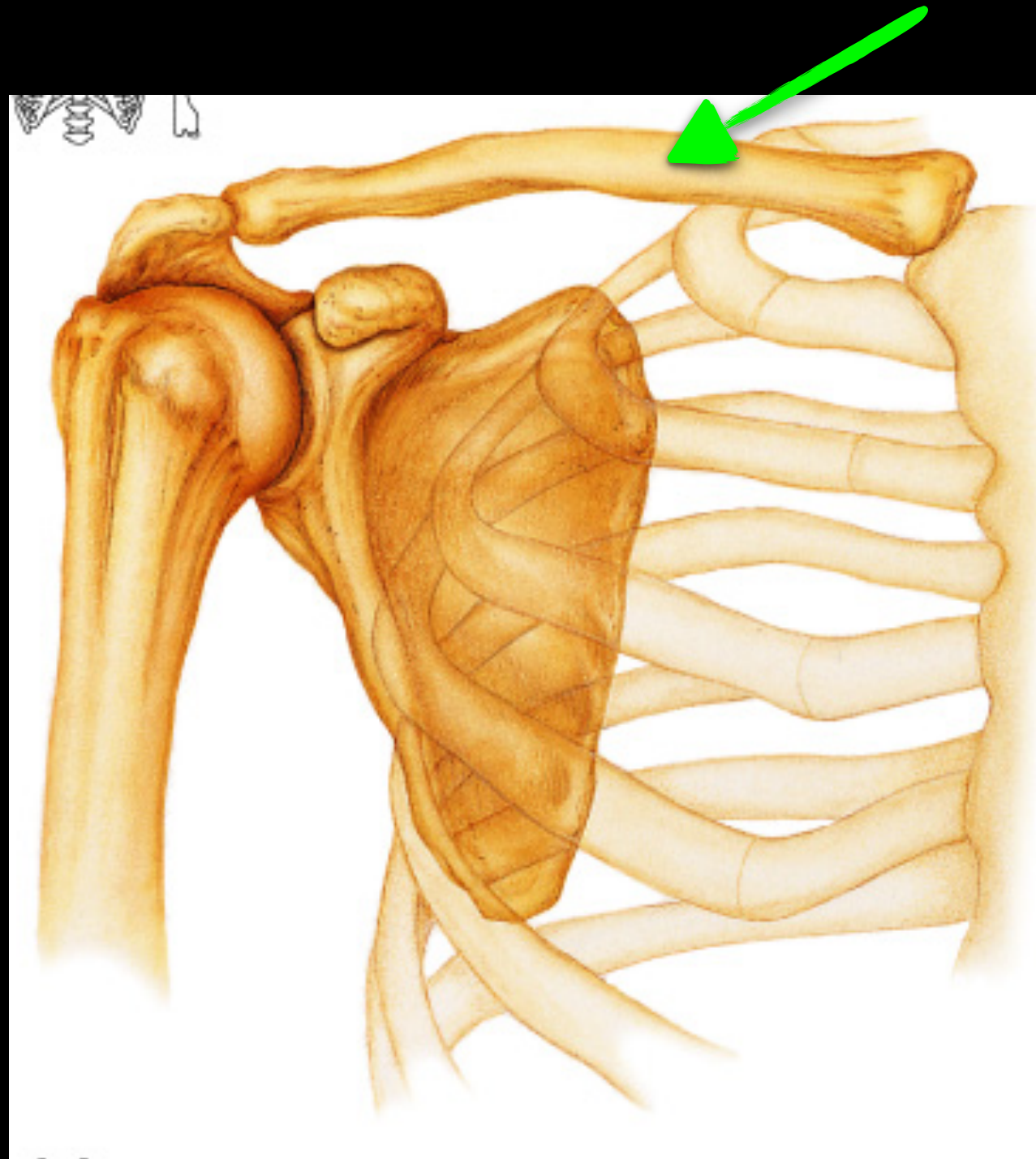

ARM

Name?

4



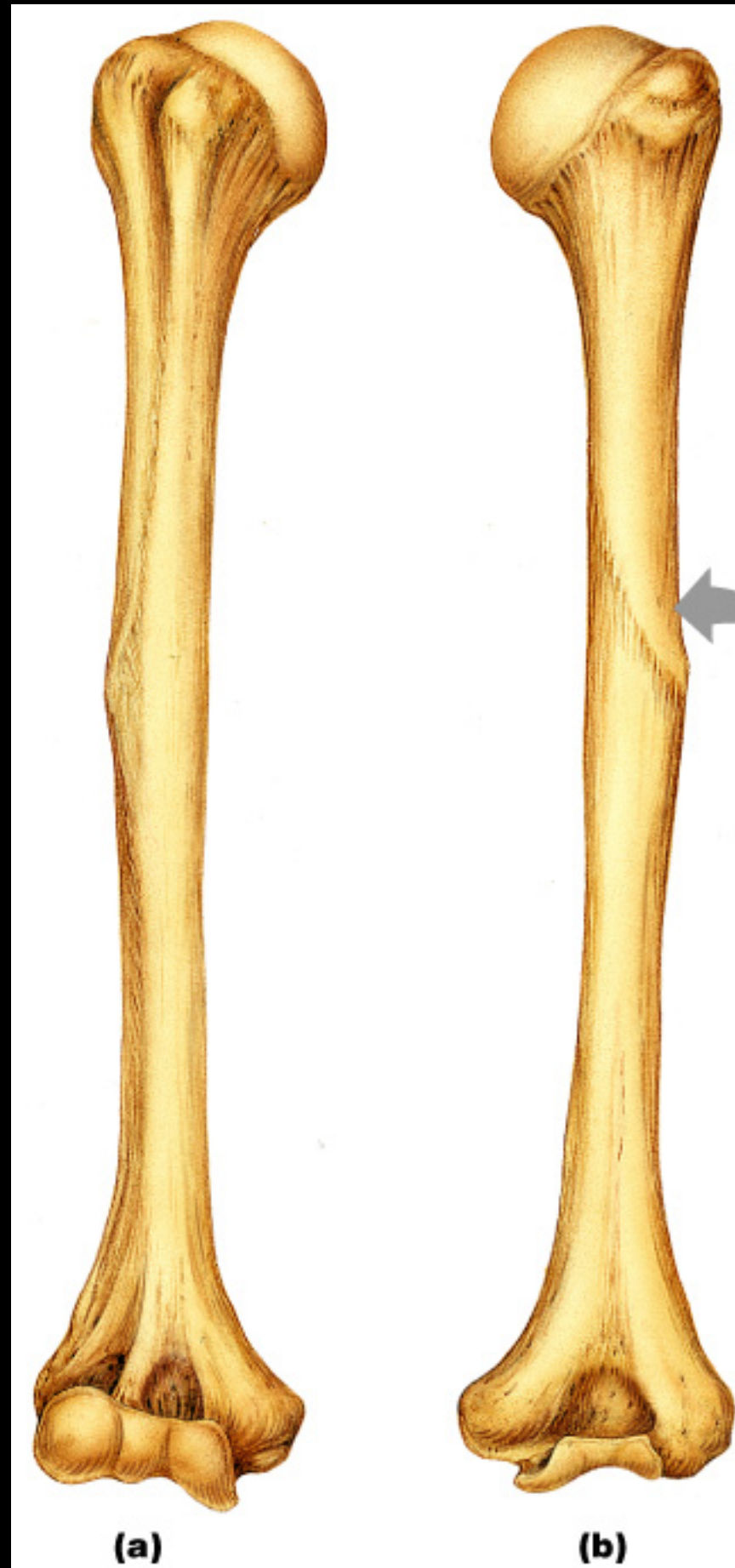

ARM



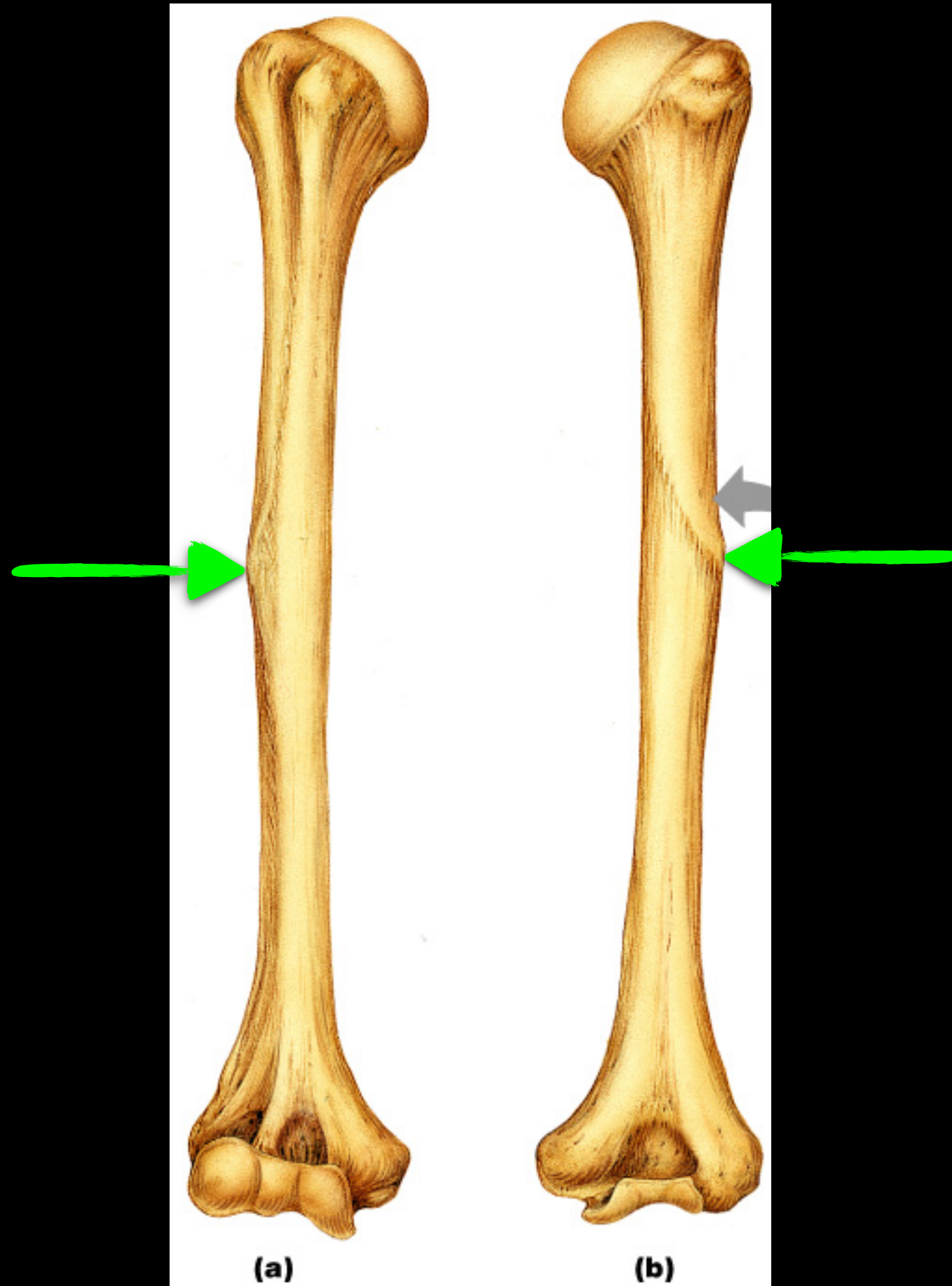

ARM



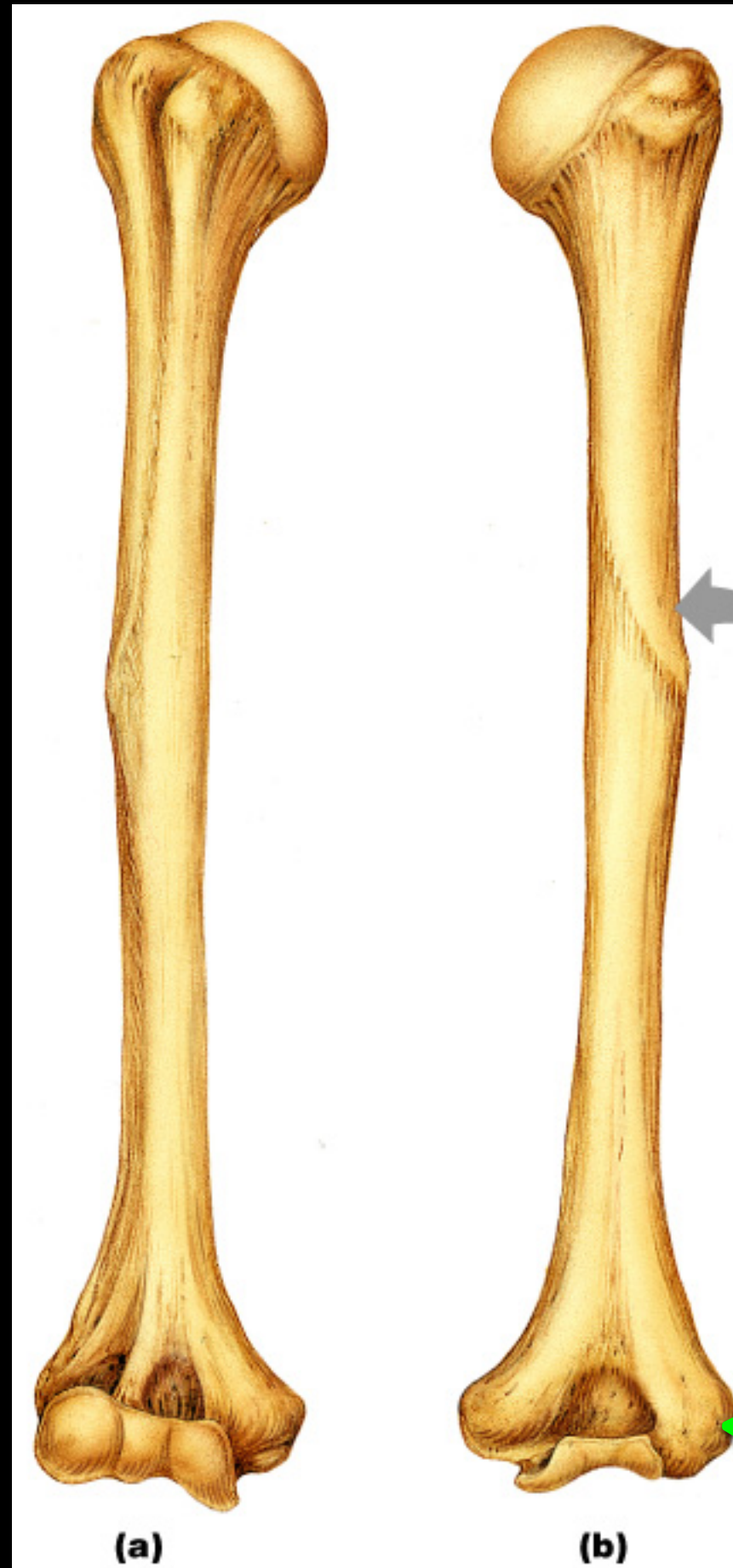

ARM



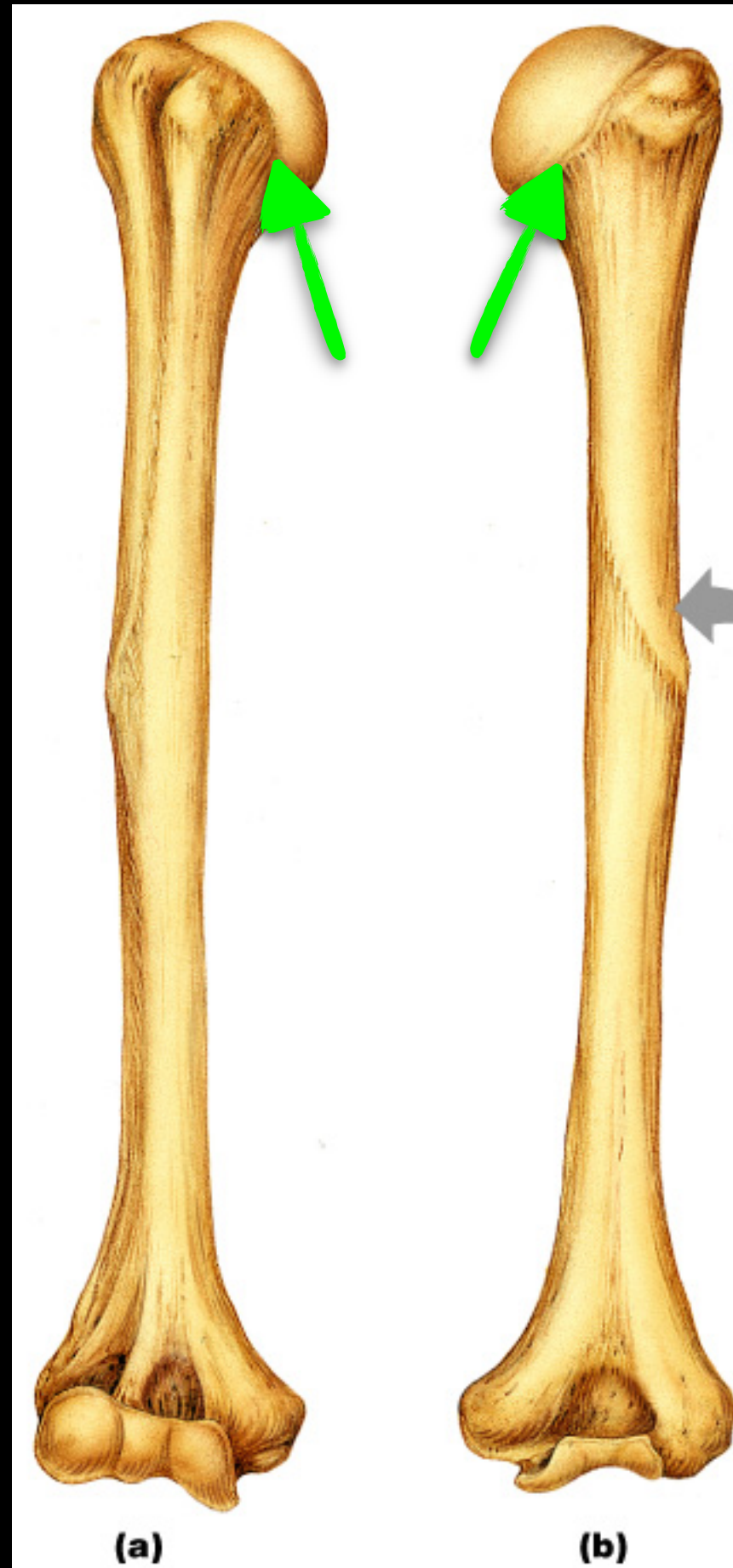

ARM



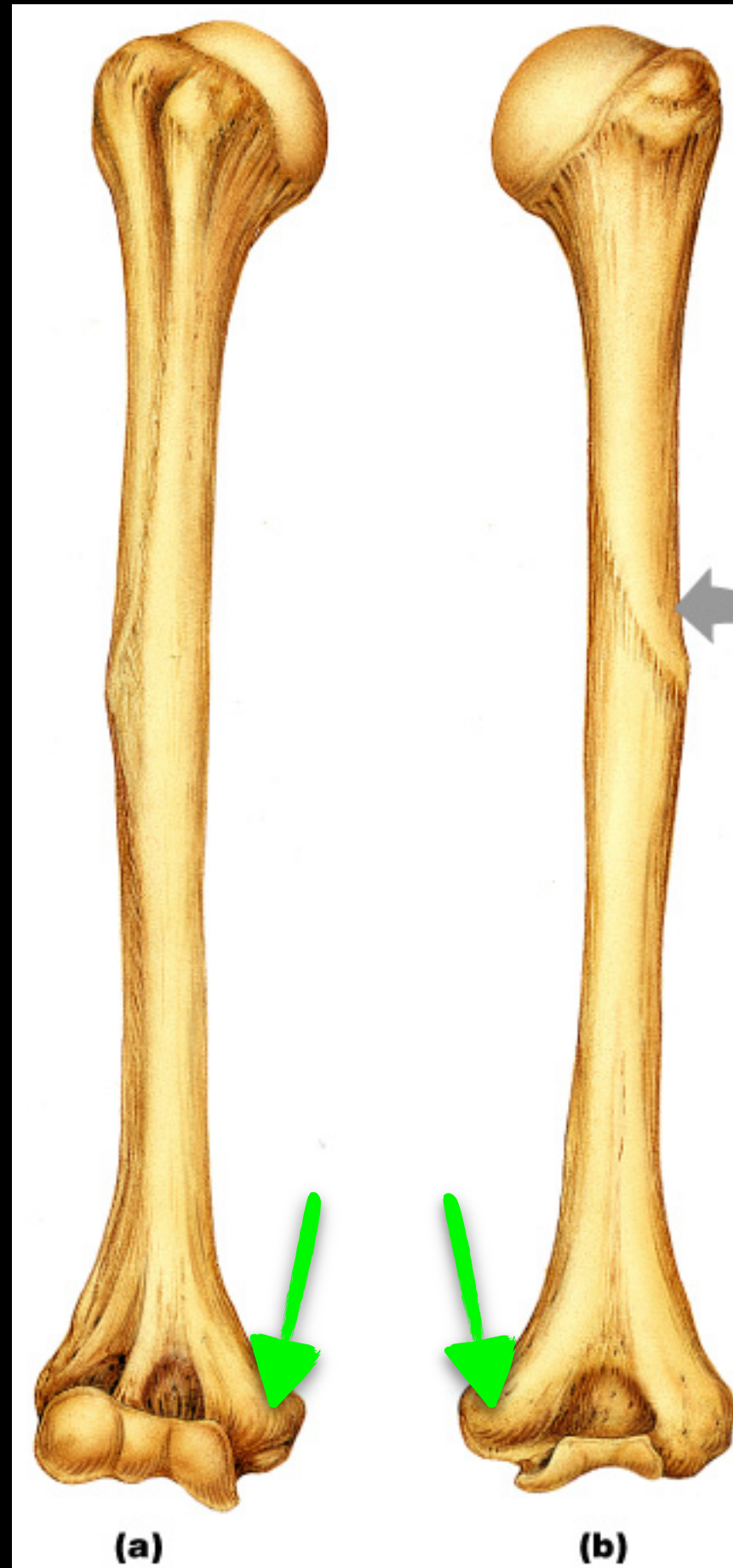

ARM



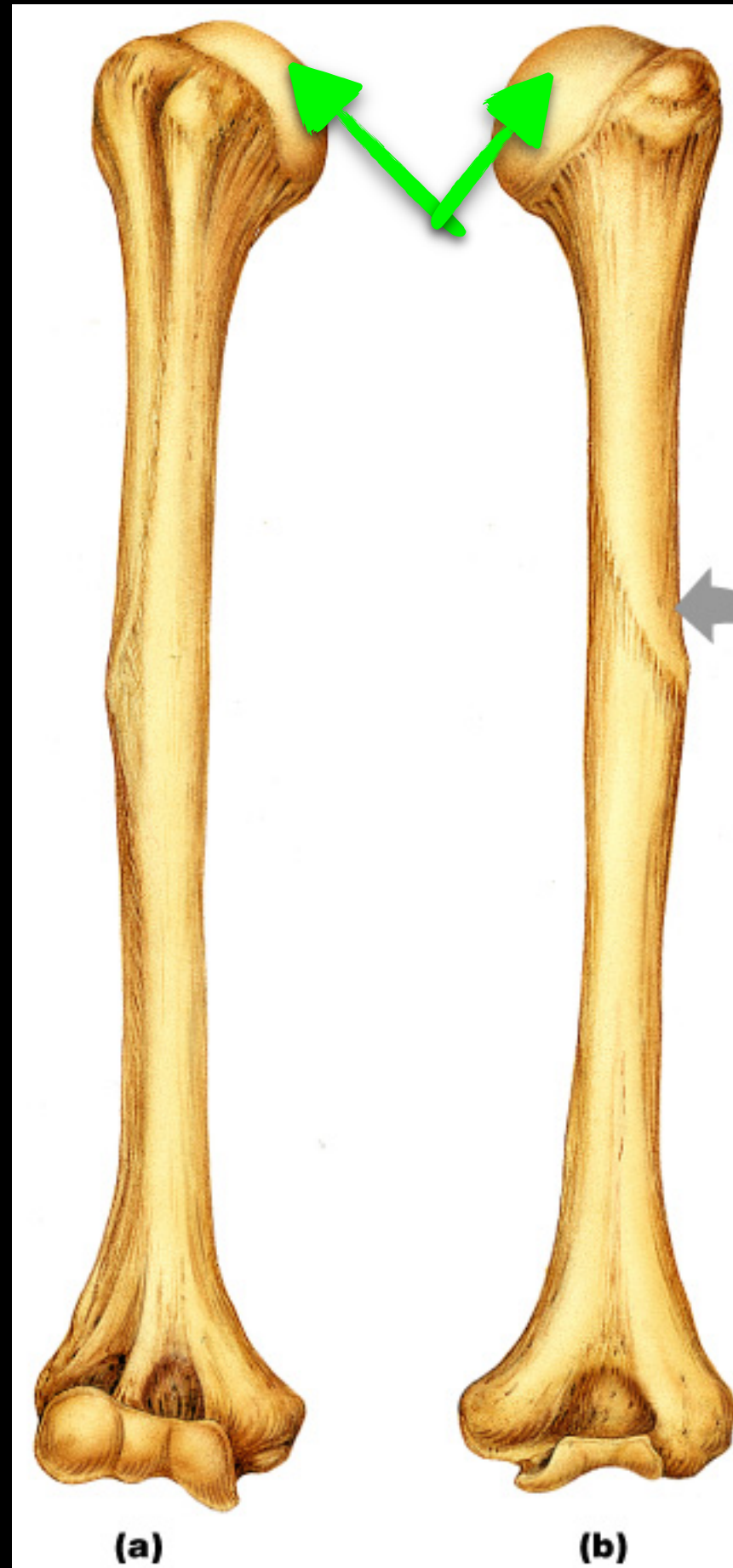

ARM

Name?

10



ARM

11



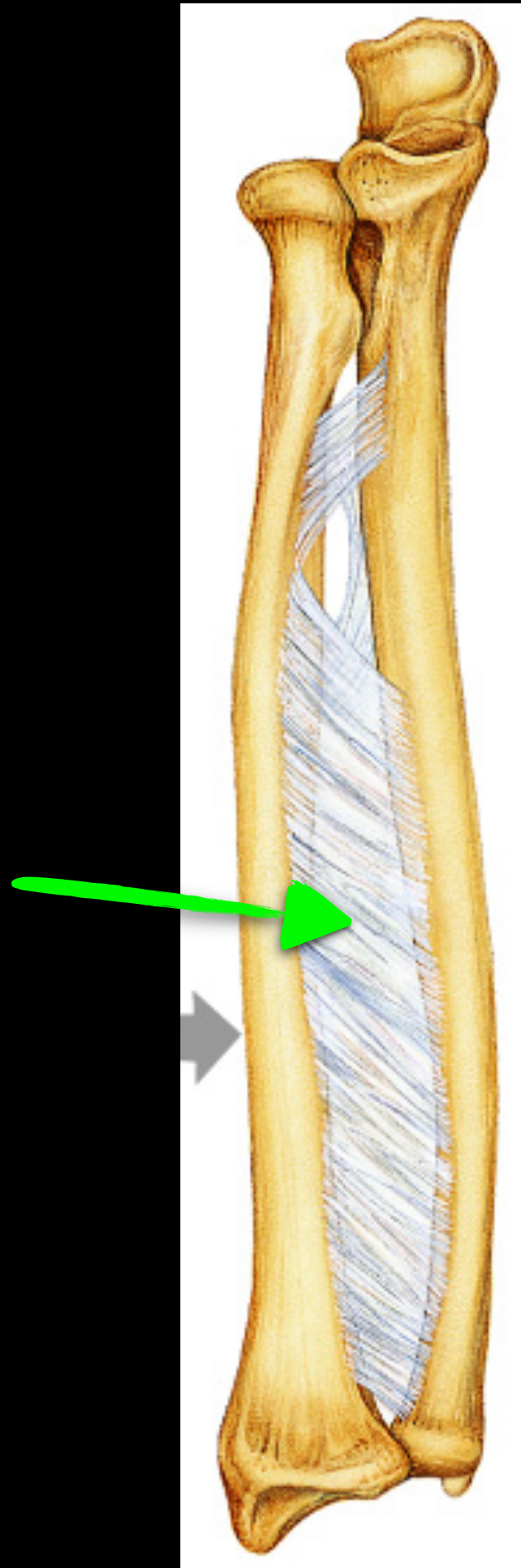

ARM

12



ARM

13



ARM

14



ARM

15



ARM

16



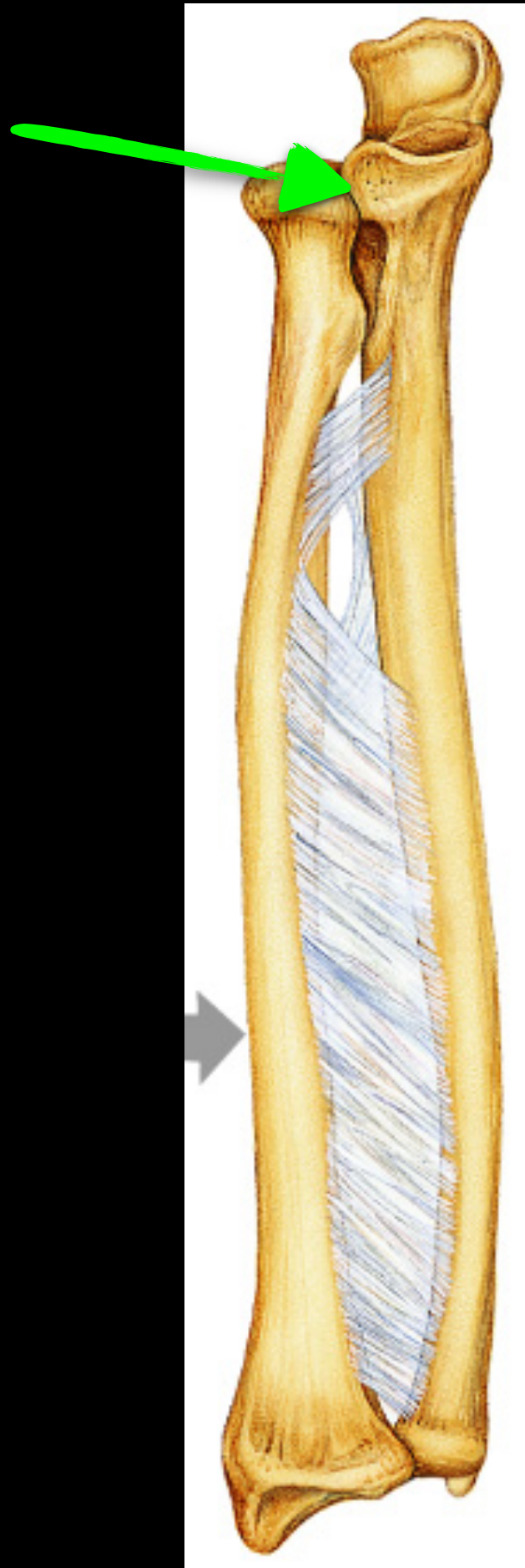

HAND

17



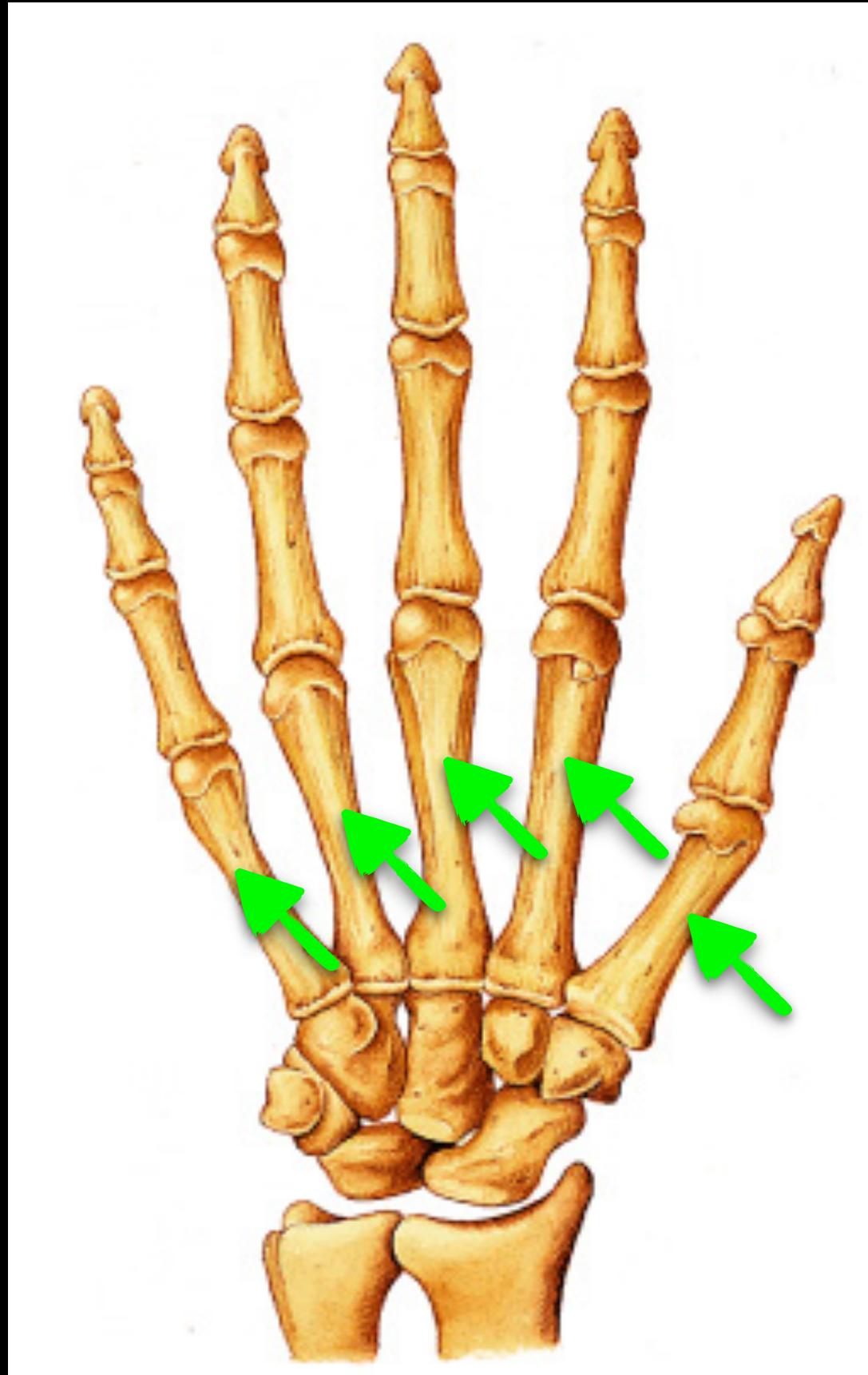

HAND

18



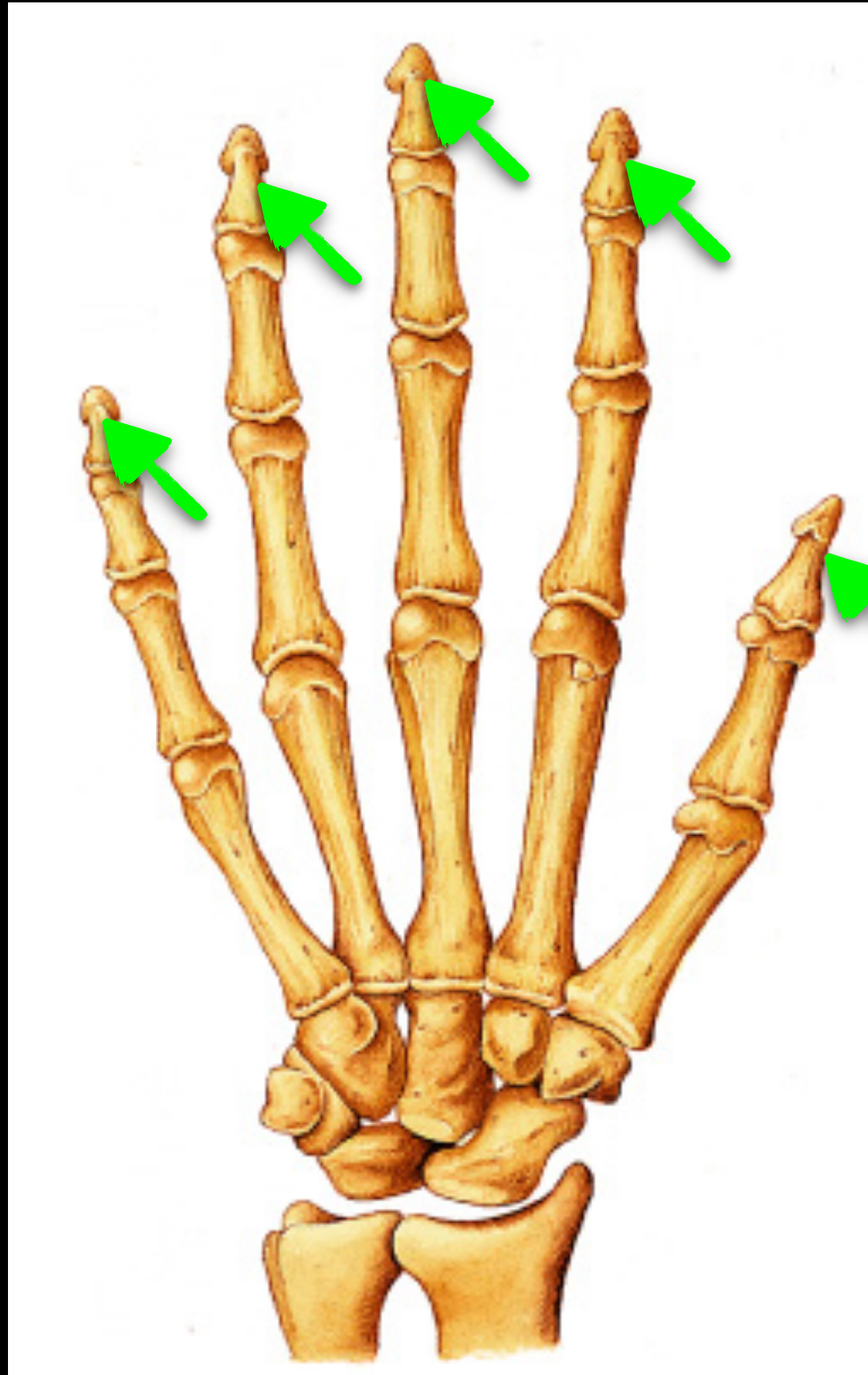

HAND

19



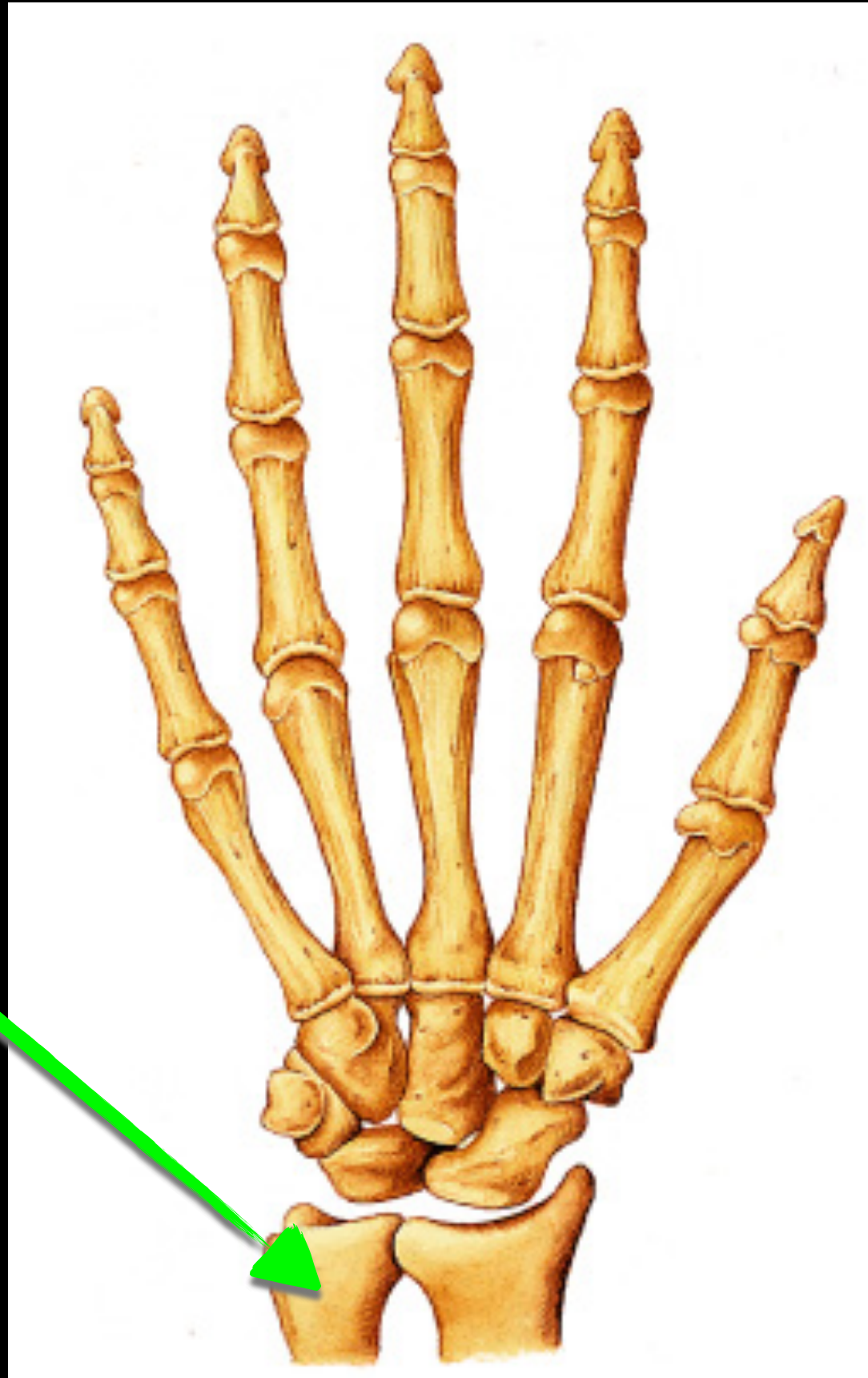

HAND

20



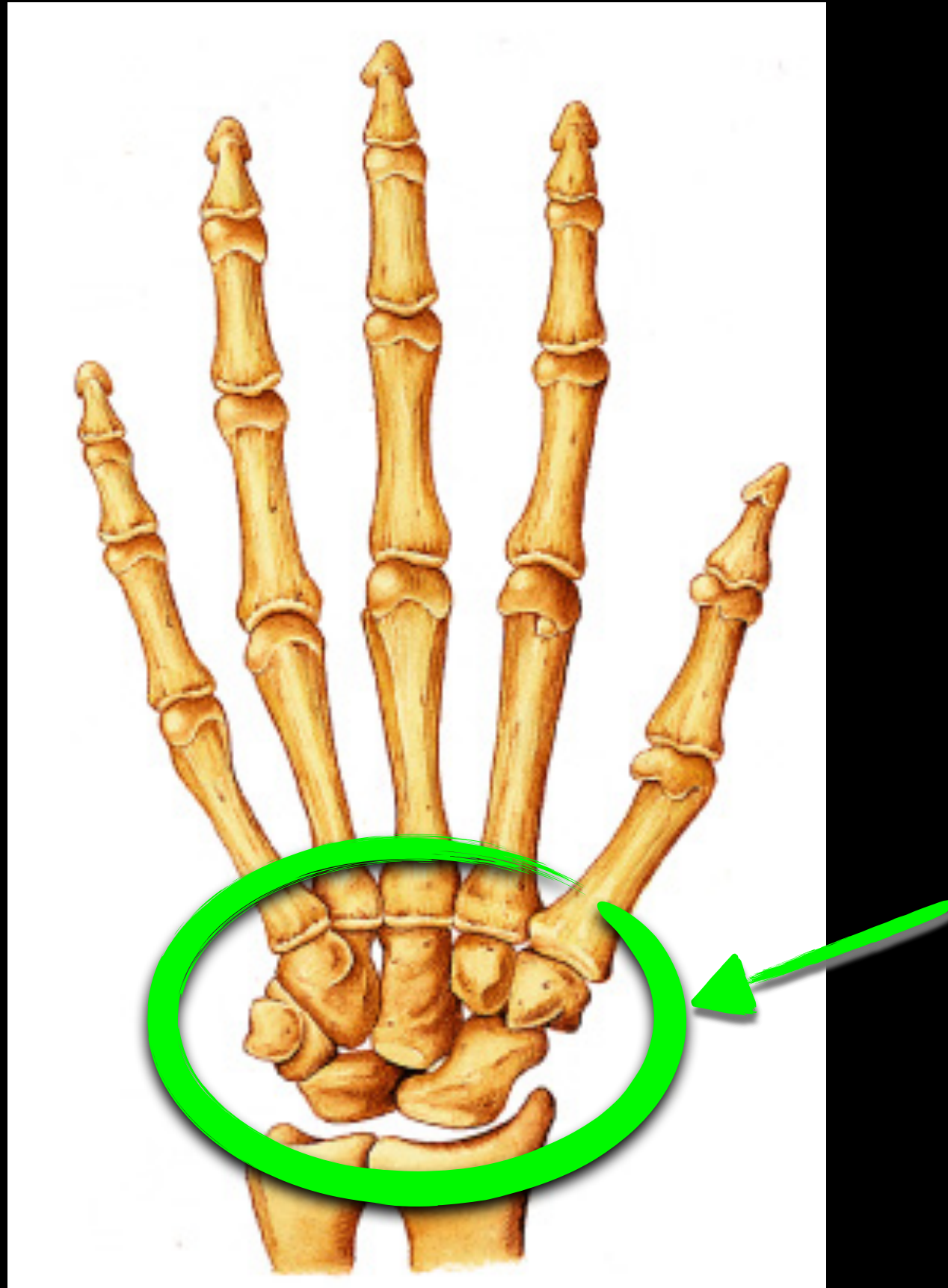

HAND

21



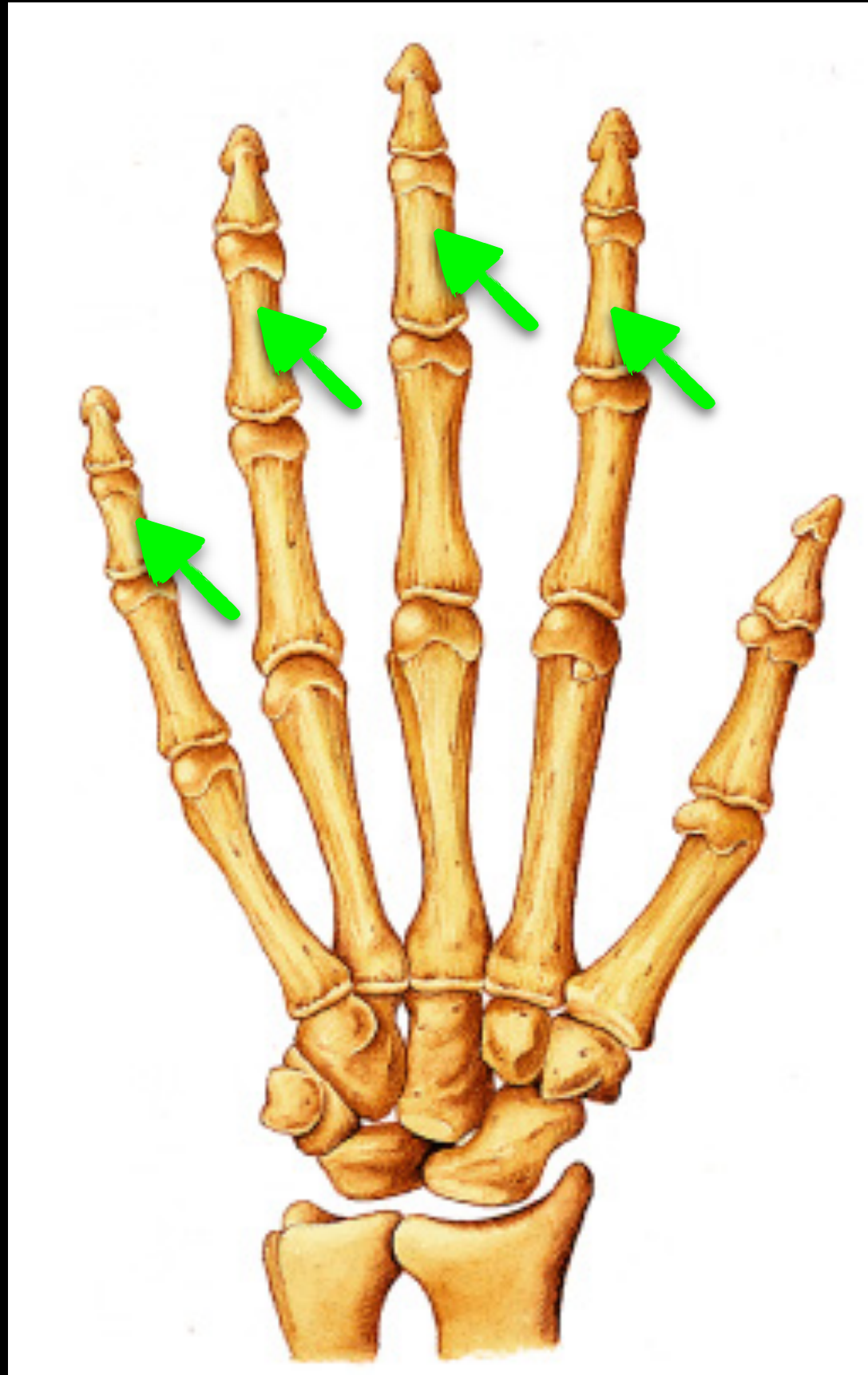

HAND

22



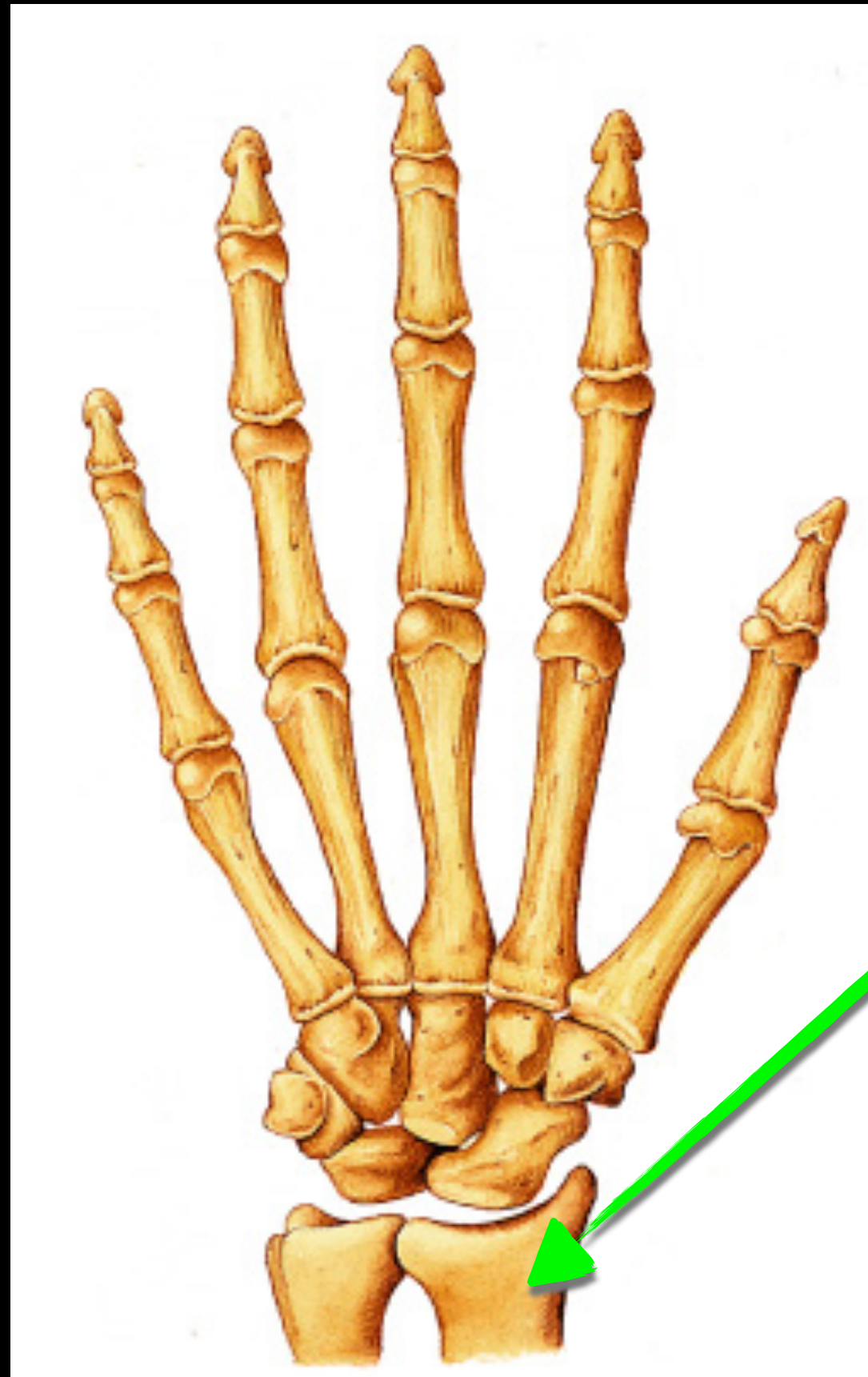

HAND

23

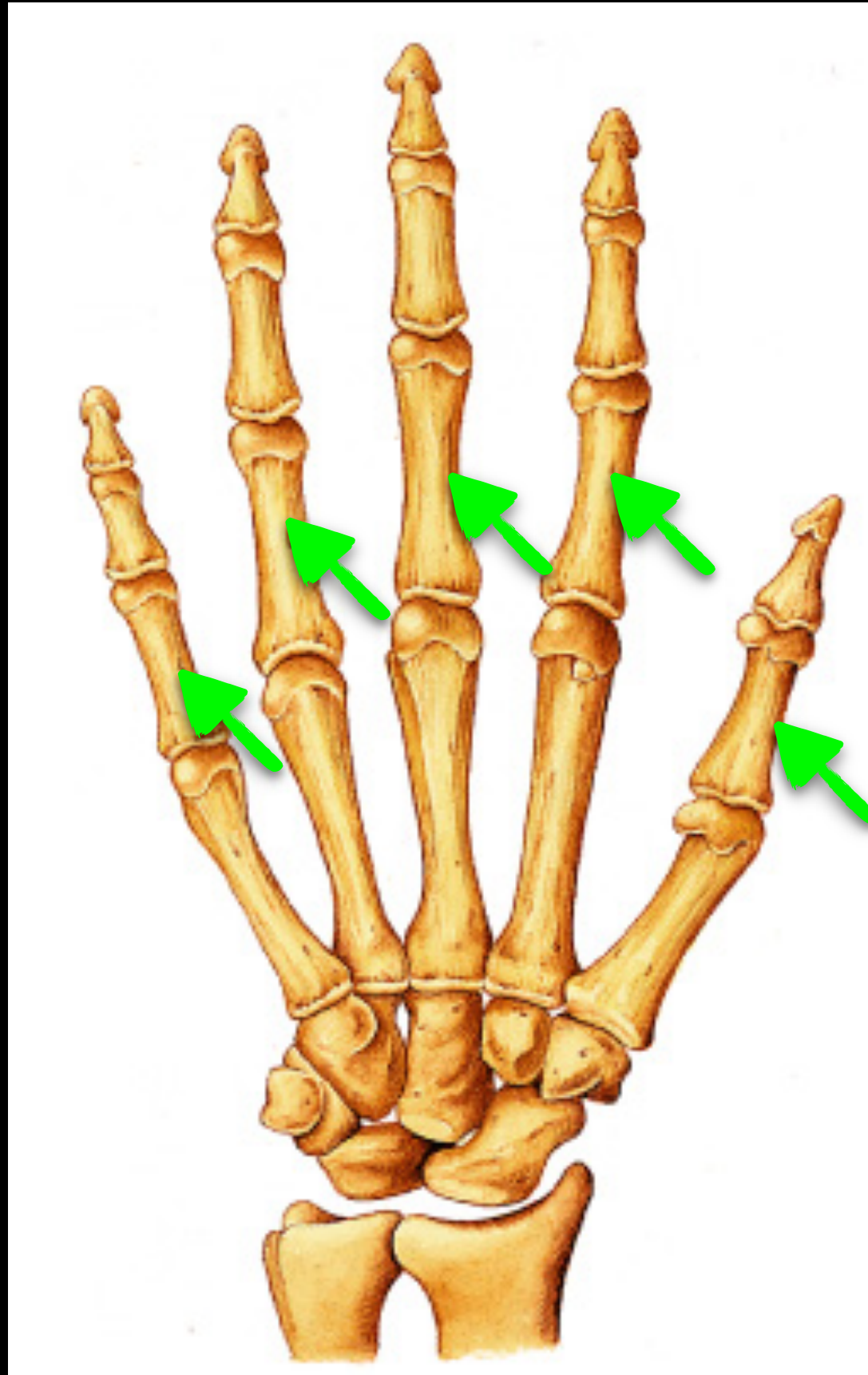

Answers!!!



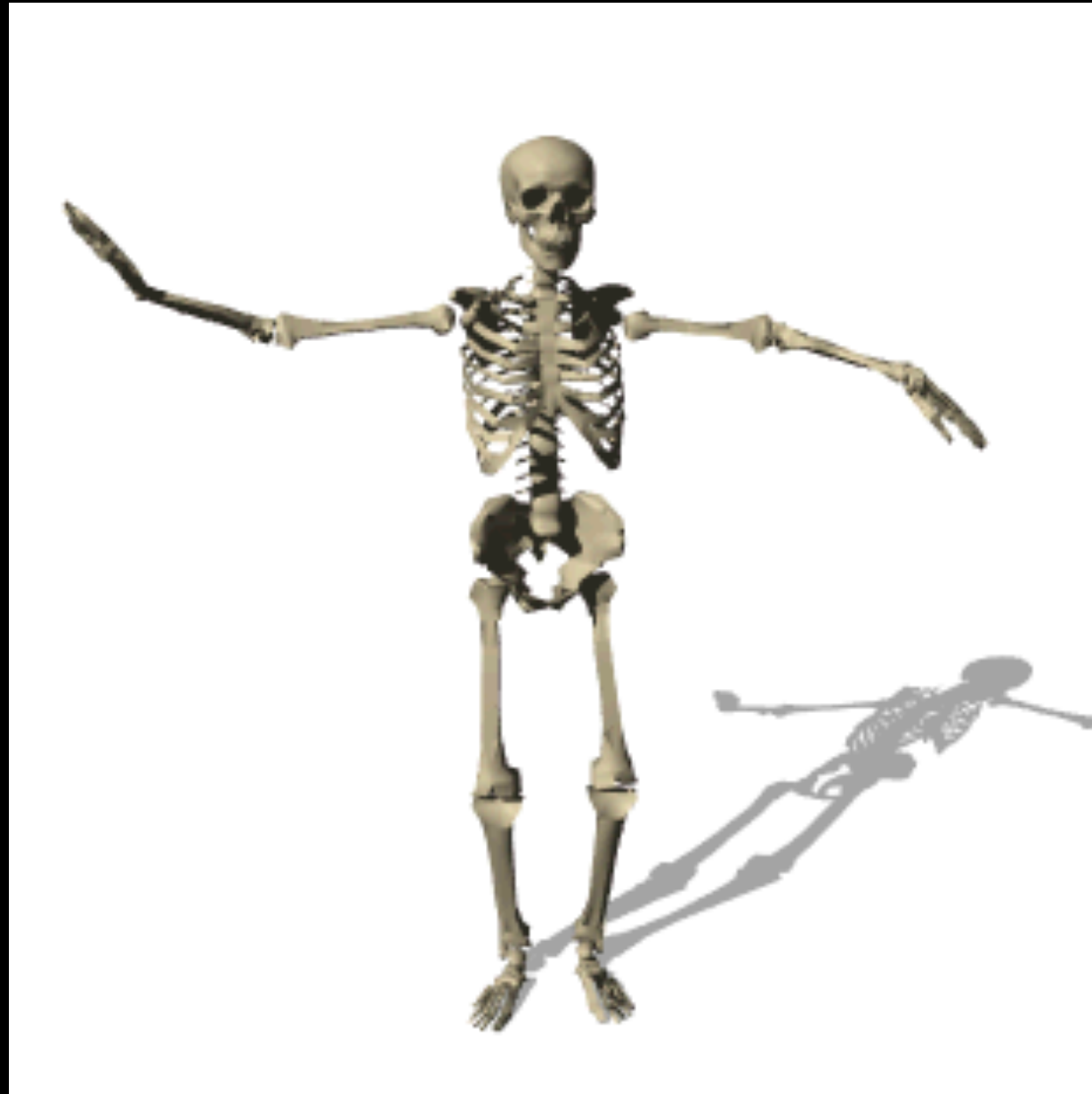

SHOULDER GIRDLE

Scapula



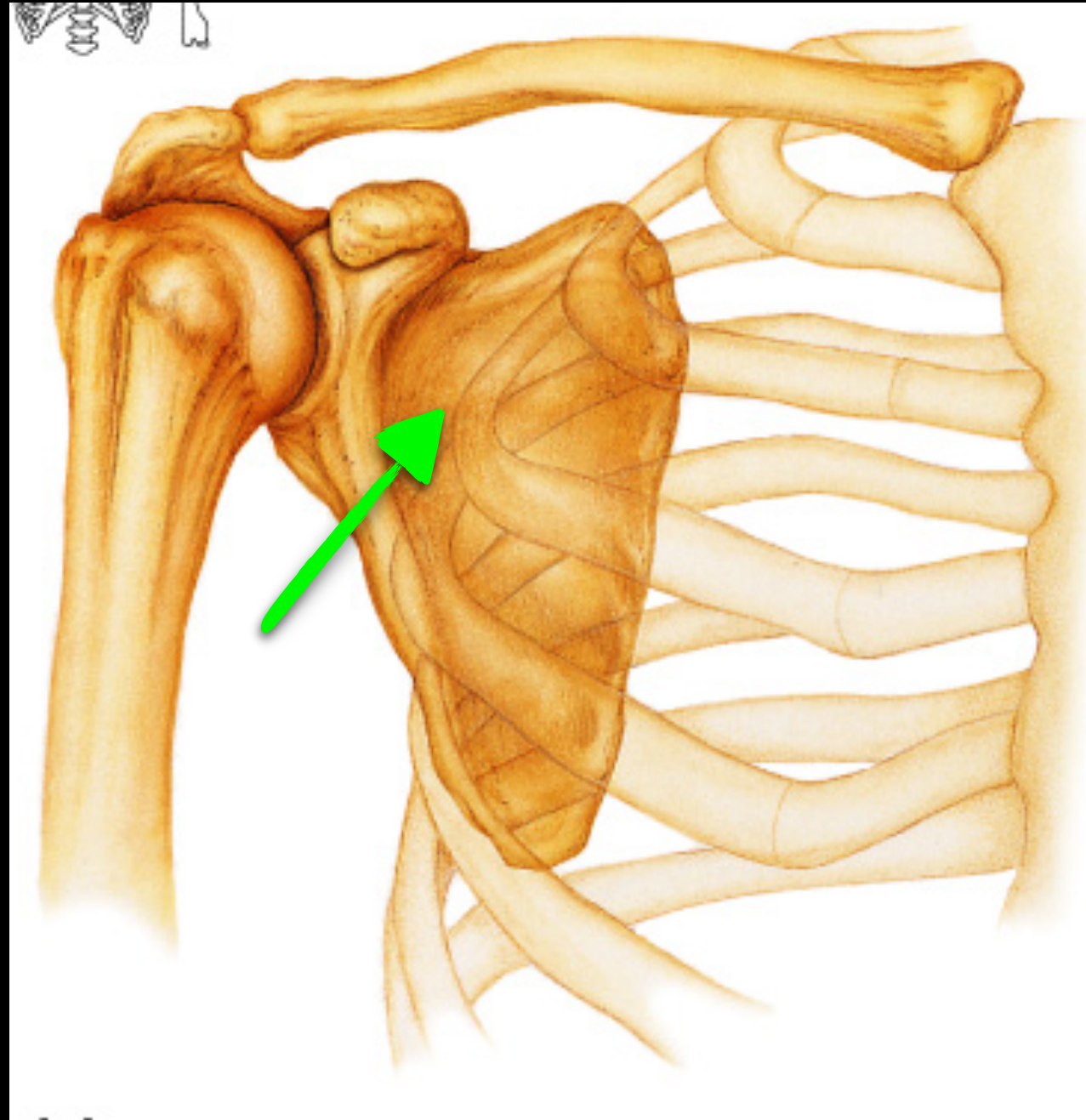

SHOULDER GIRDLE

Acromio-
Clavicular
Joint



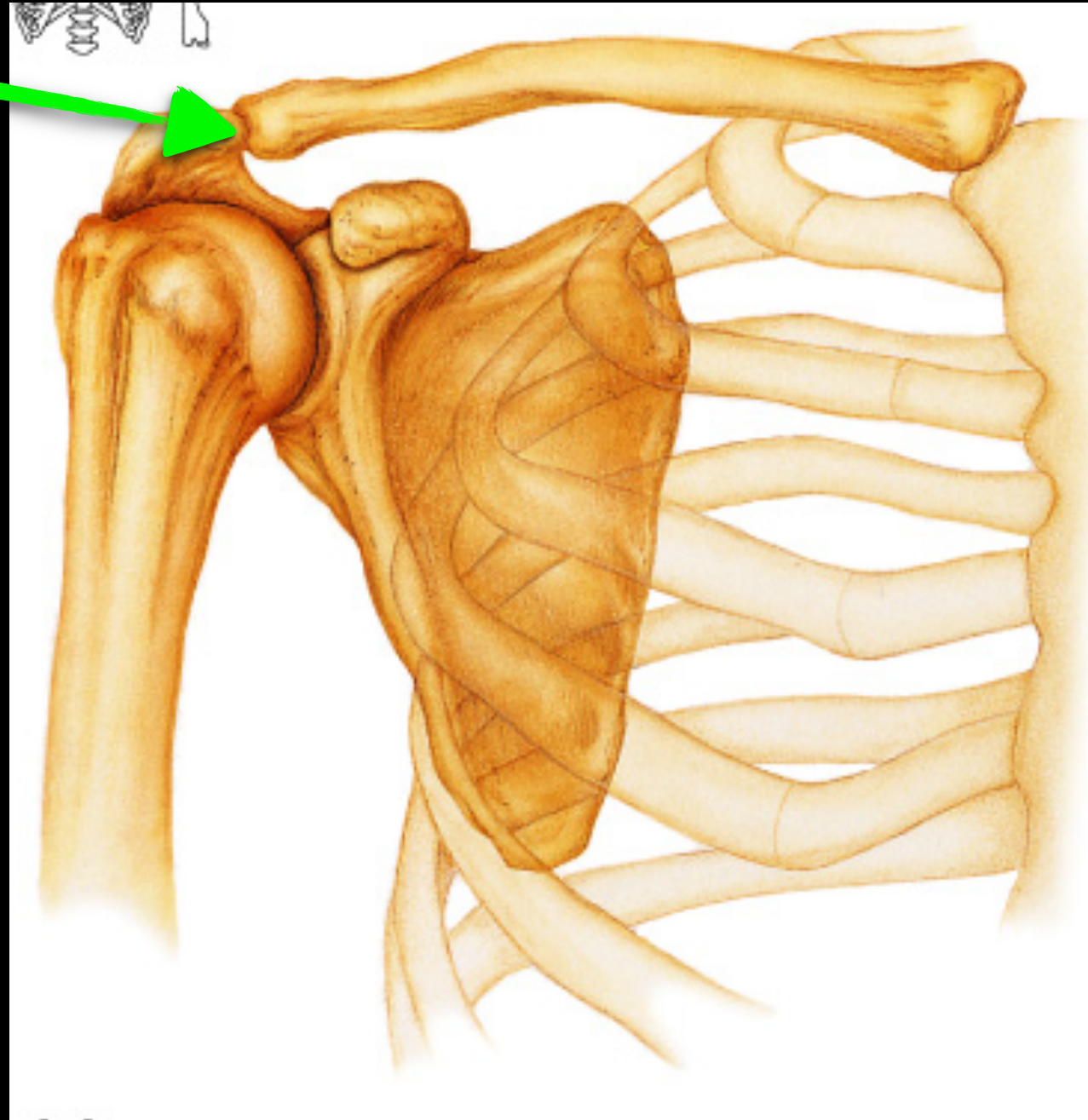

SHOULDER GIRDLE

3

Clavicle



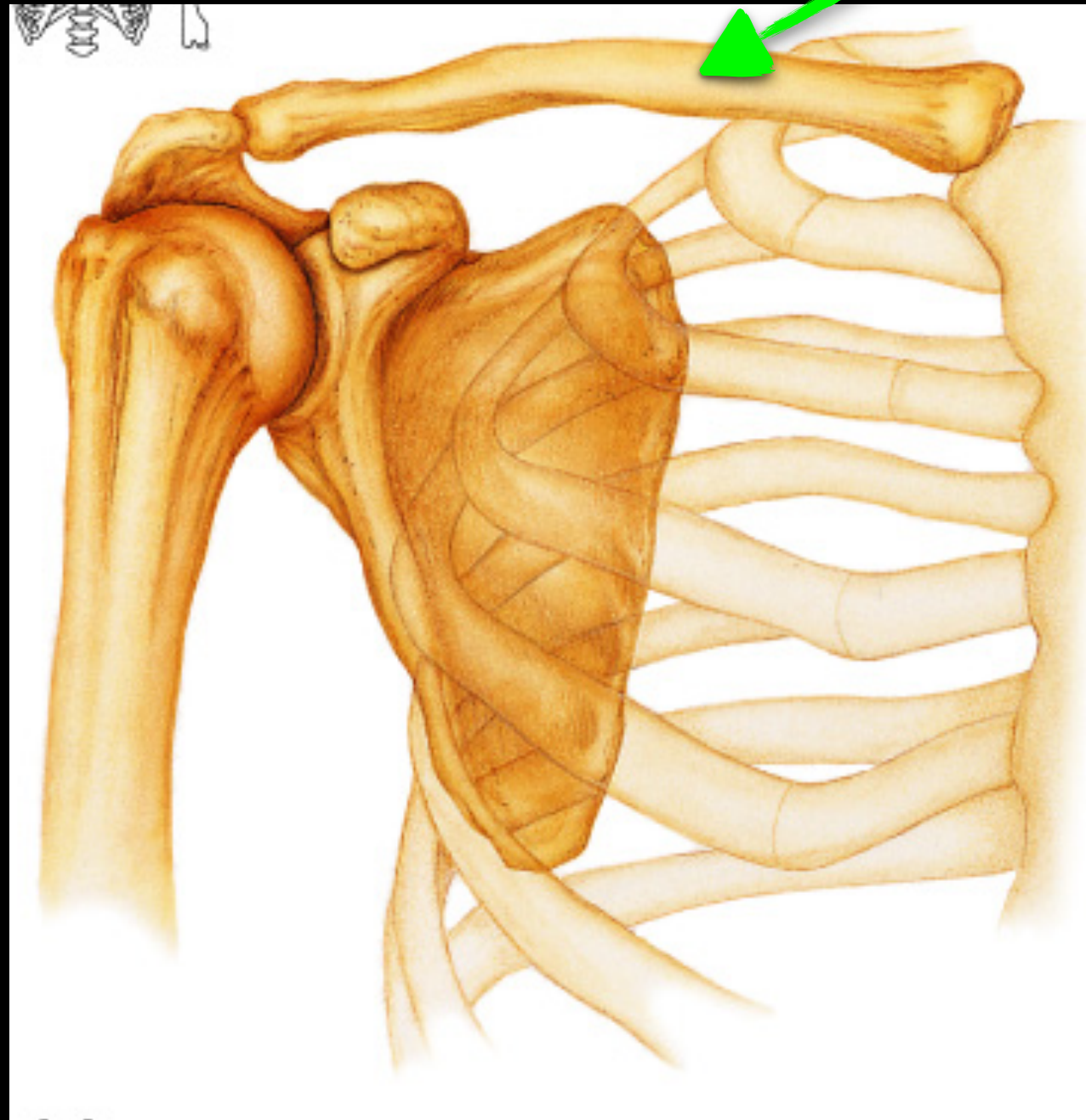

ARM

Humorous

4



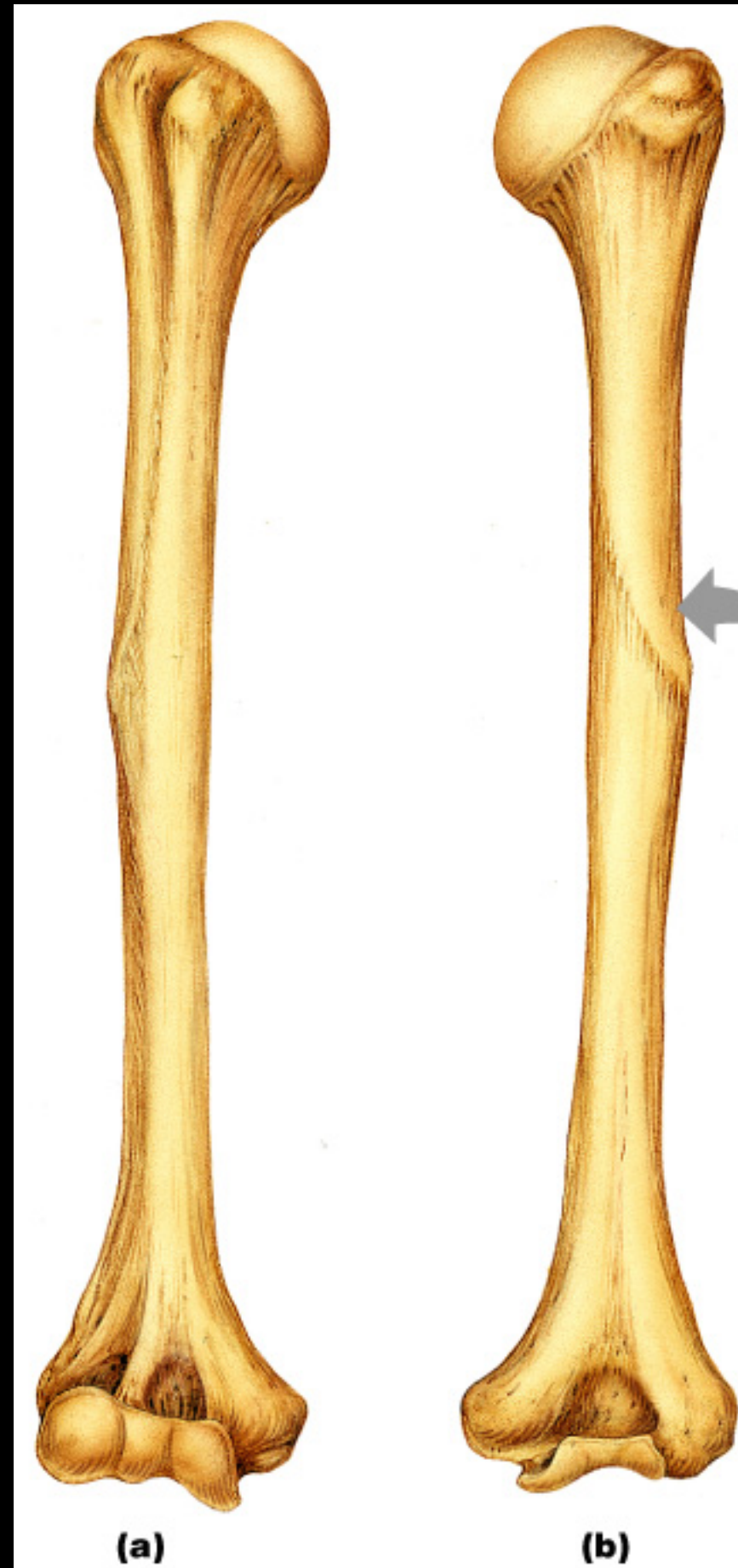

ARM

Humerous

5



Deltoid
Tuberosity

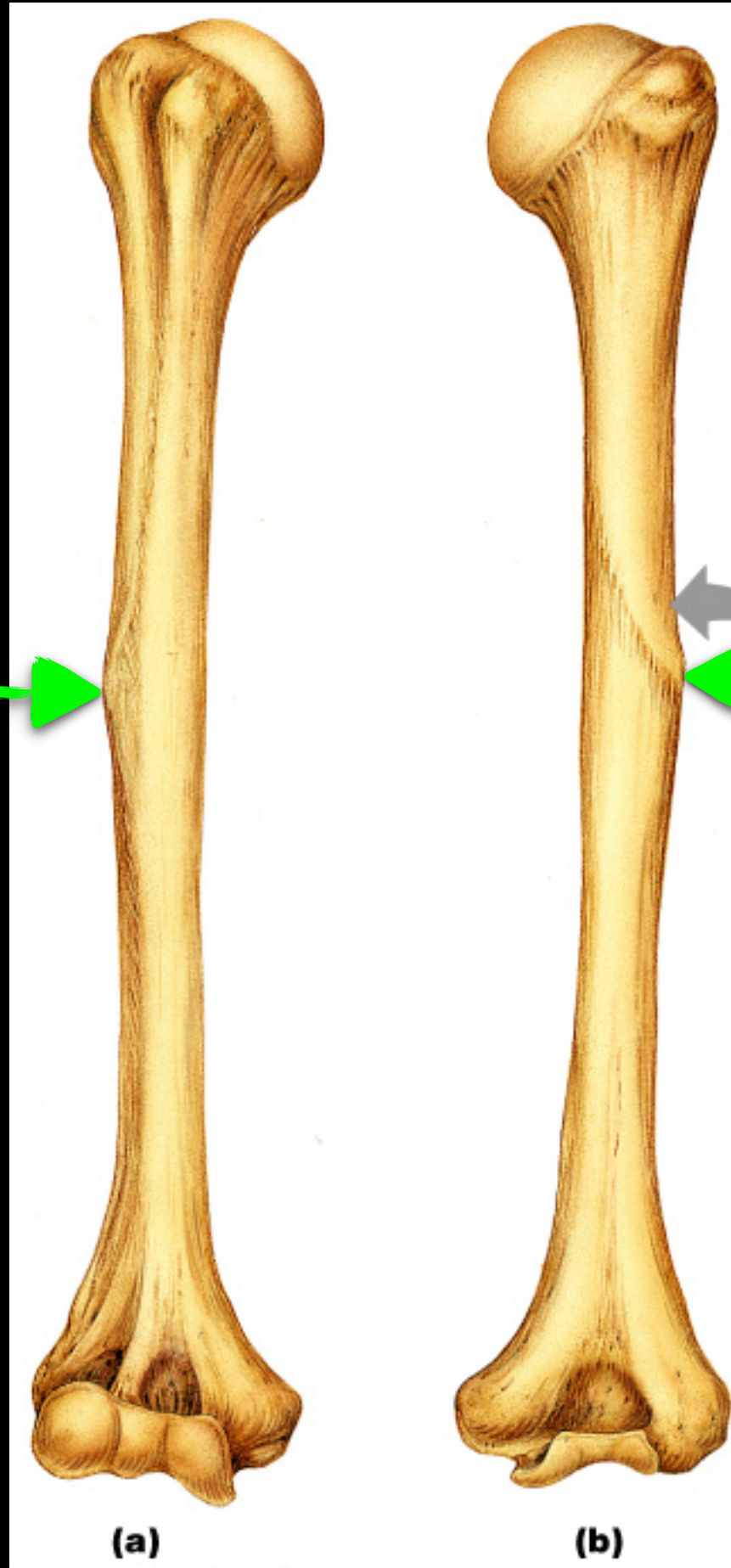

(a)

(b)

ARM

Humerous



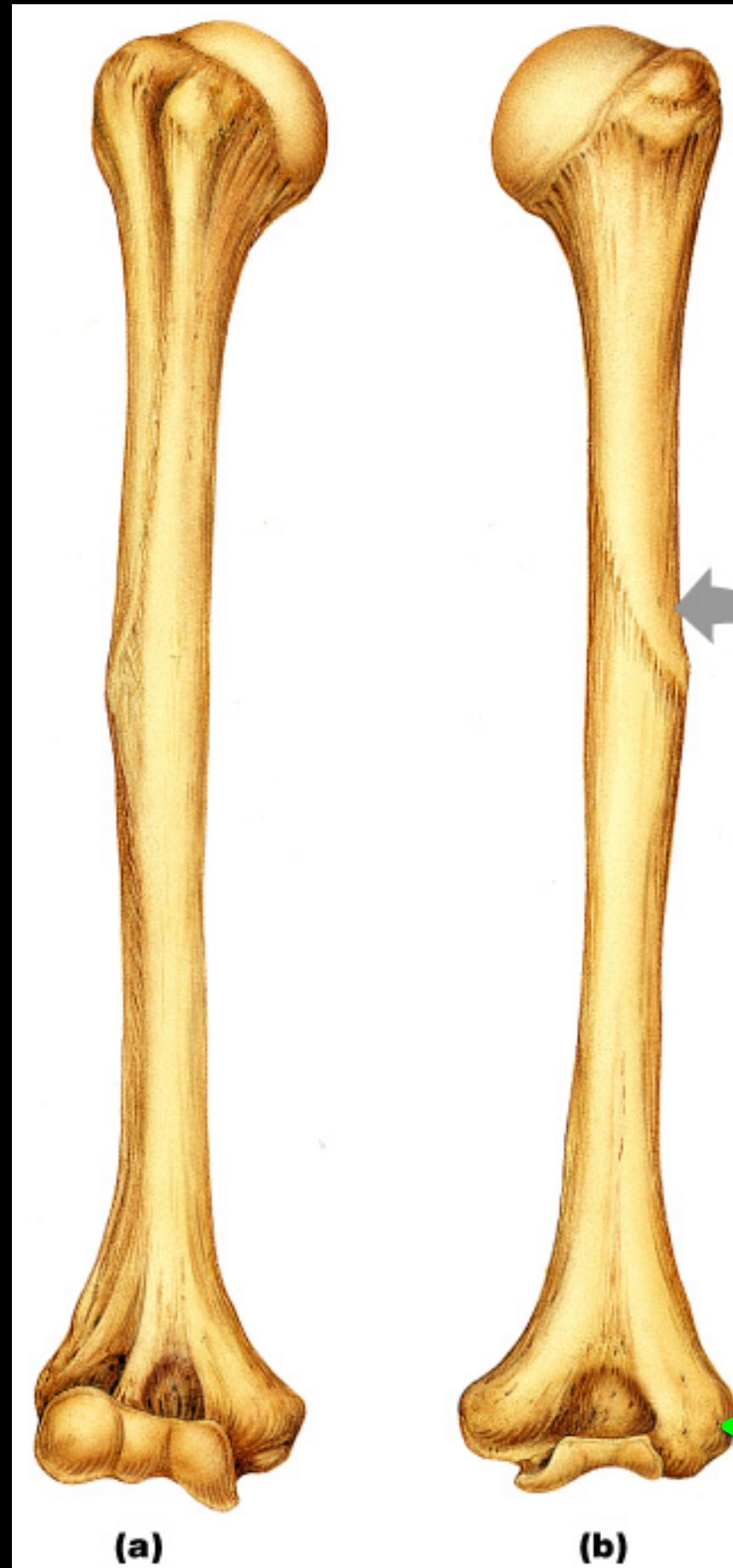

Lateral
epicondyle

ARM

Humerous



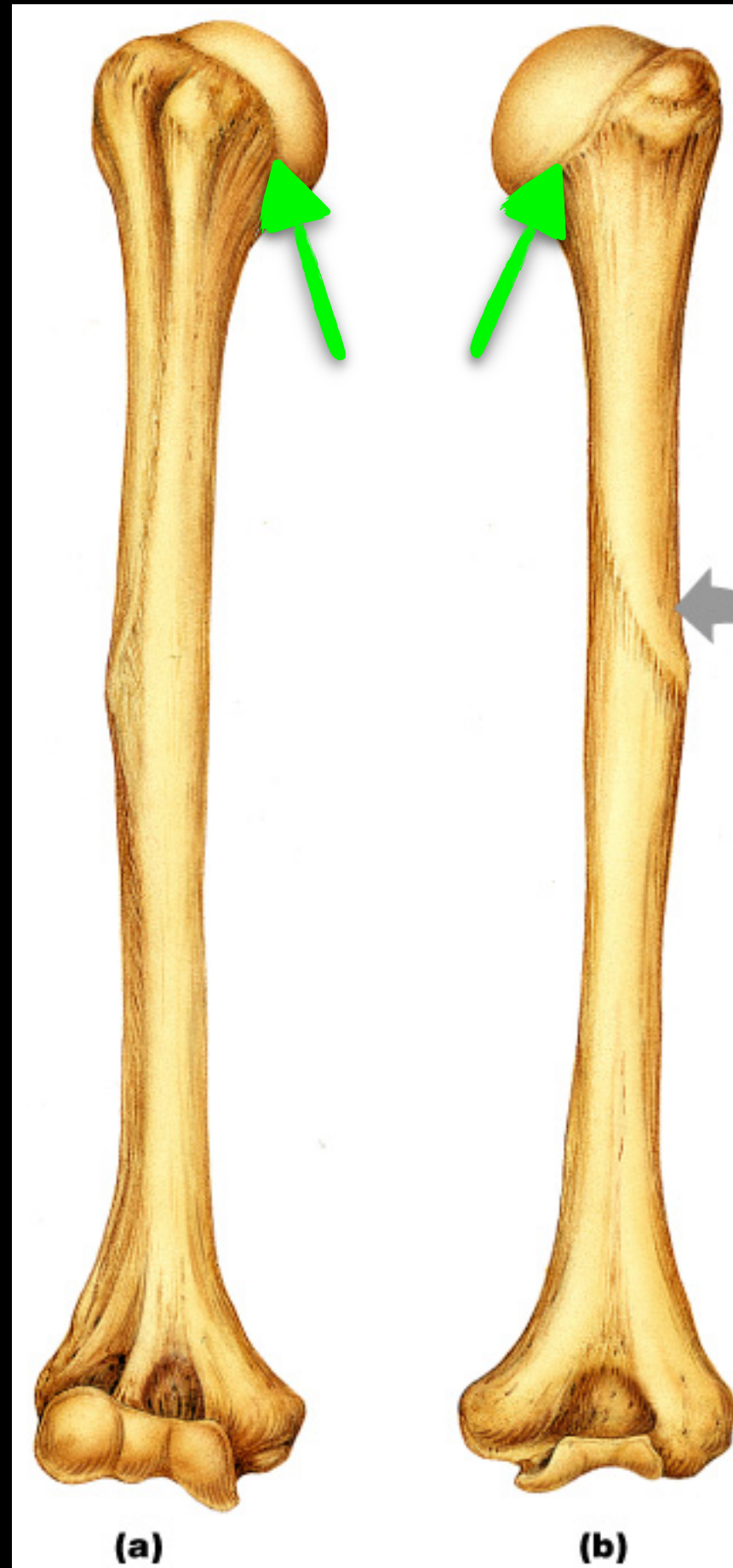

Neck

ARM

Humerous

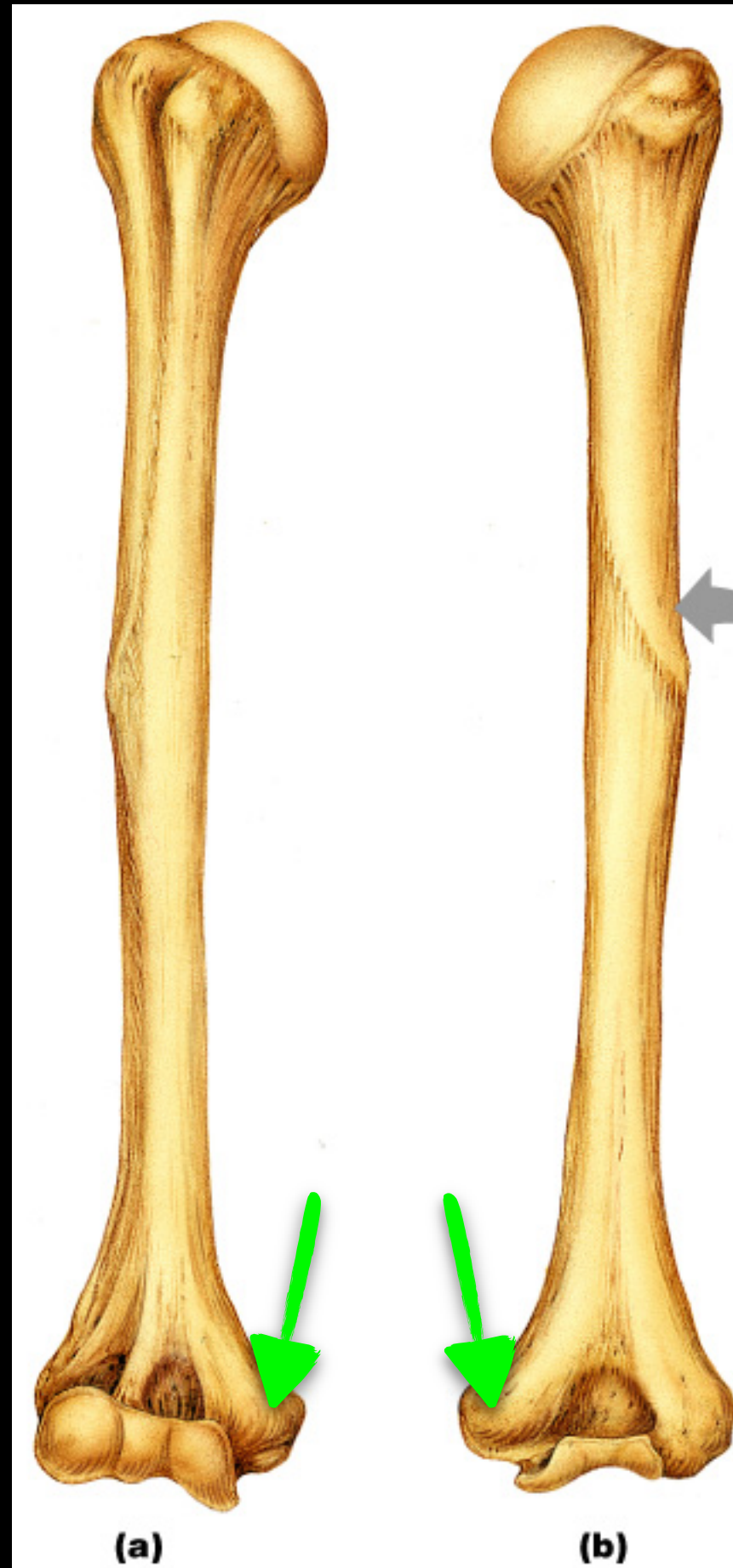

Medial
epicondyle

ARM

Humerous

Head



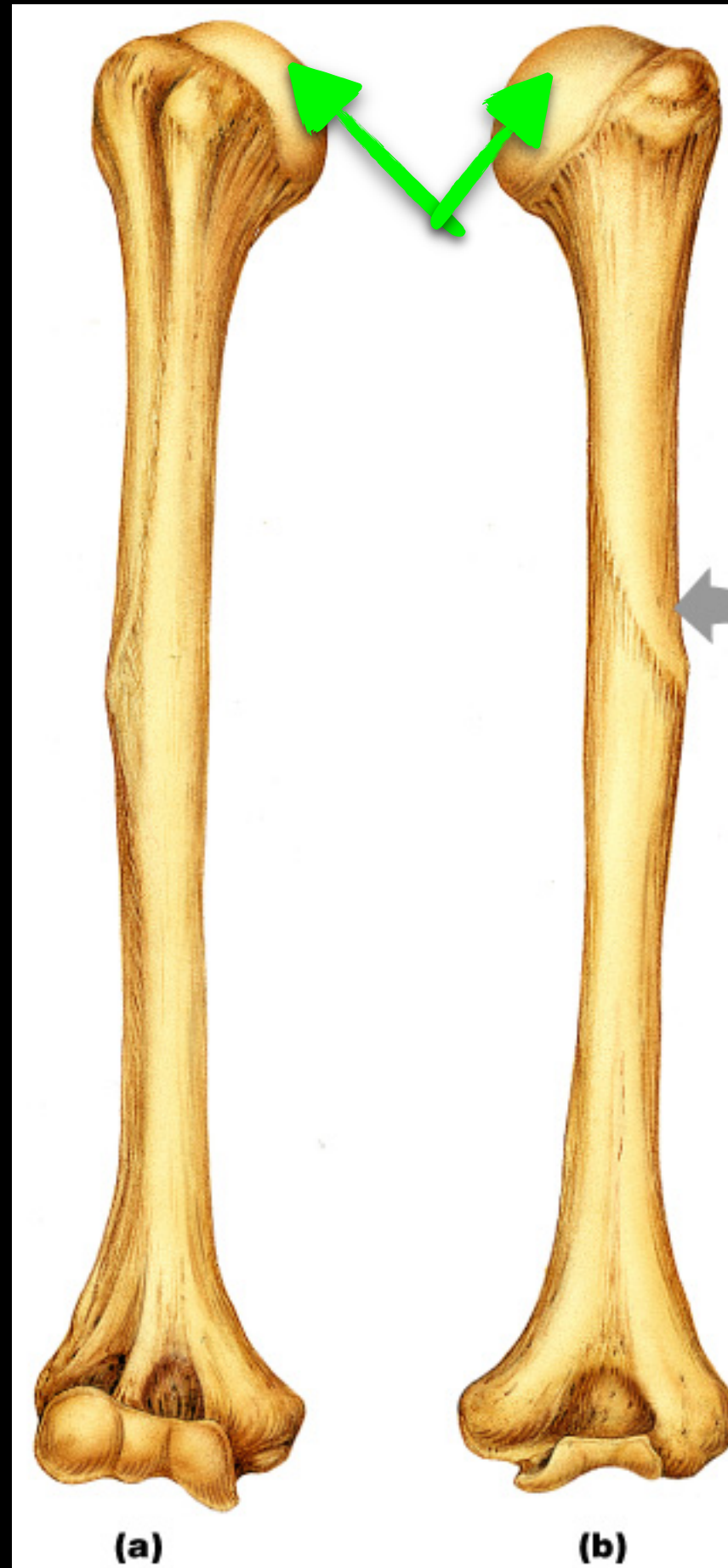

ARM

Radius
&
Ulna



ARM

Radius & Ulna

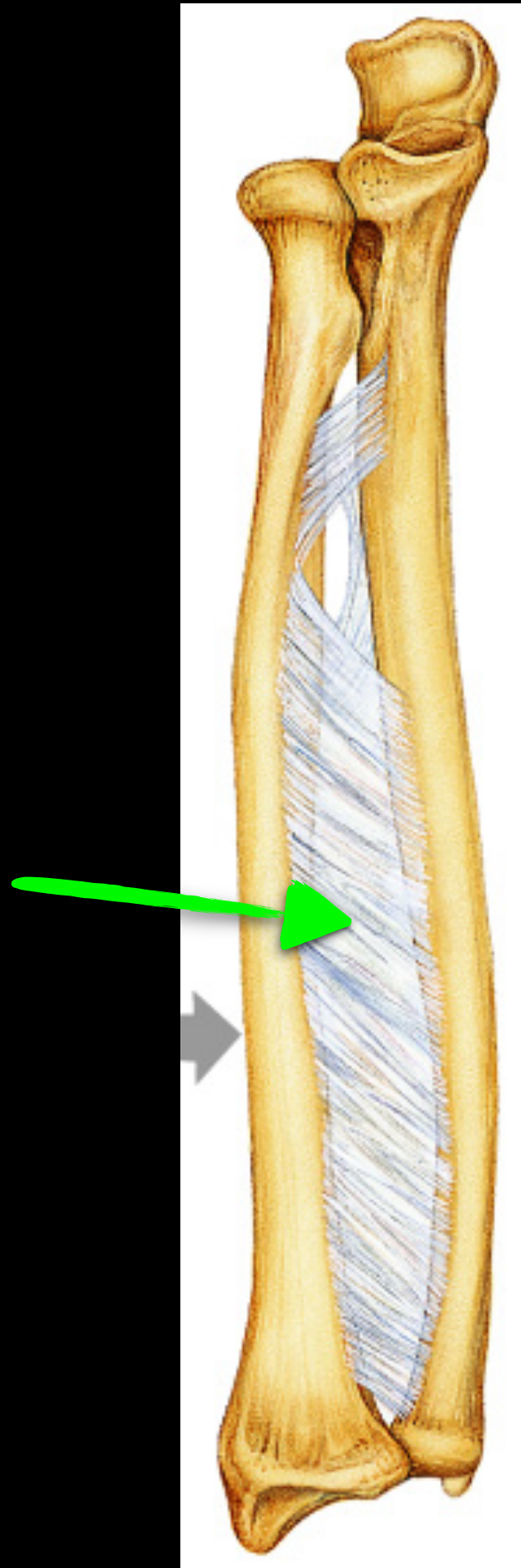

Inter-osseus
membrane

ARM

Radius & Ulna

Ulna

ARM

Radius & Ulna

Head



ARM

Radius & Ulna

Distal
radioulnar
joint

ARM

Radius & Ulna

Radius

ARM

Radius & Ulna

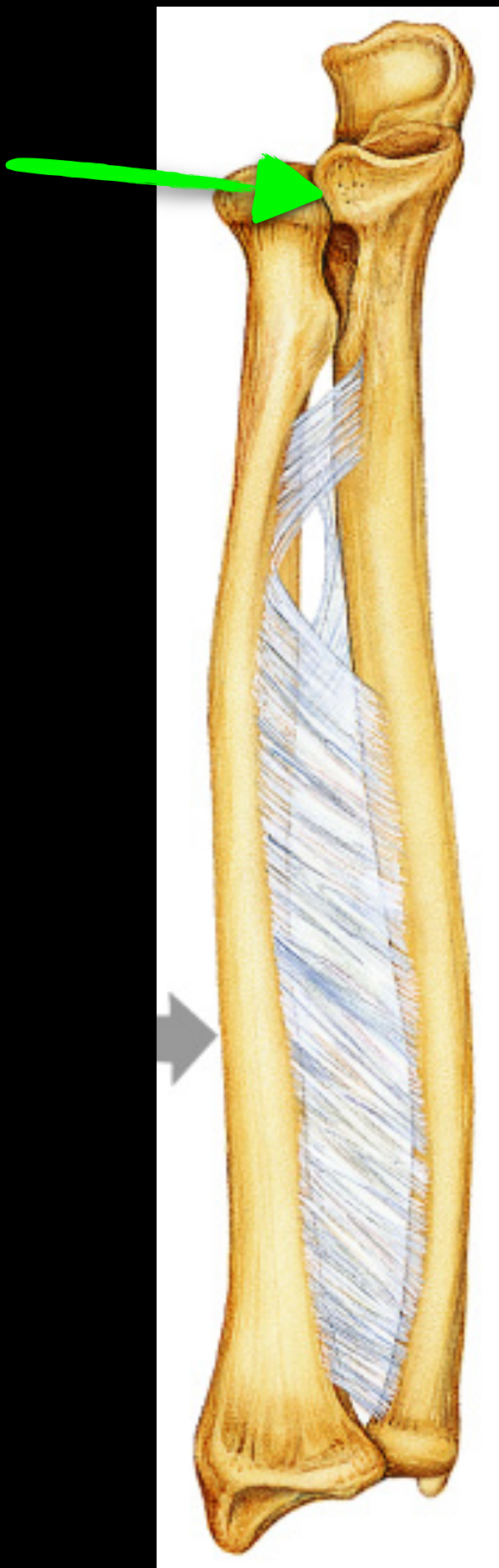

Proximal
radioulnar
joint

HAND



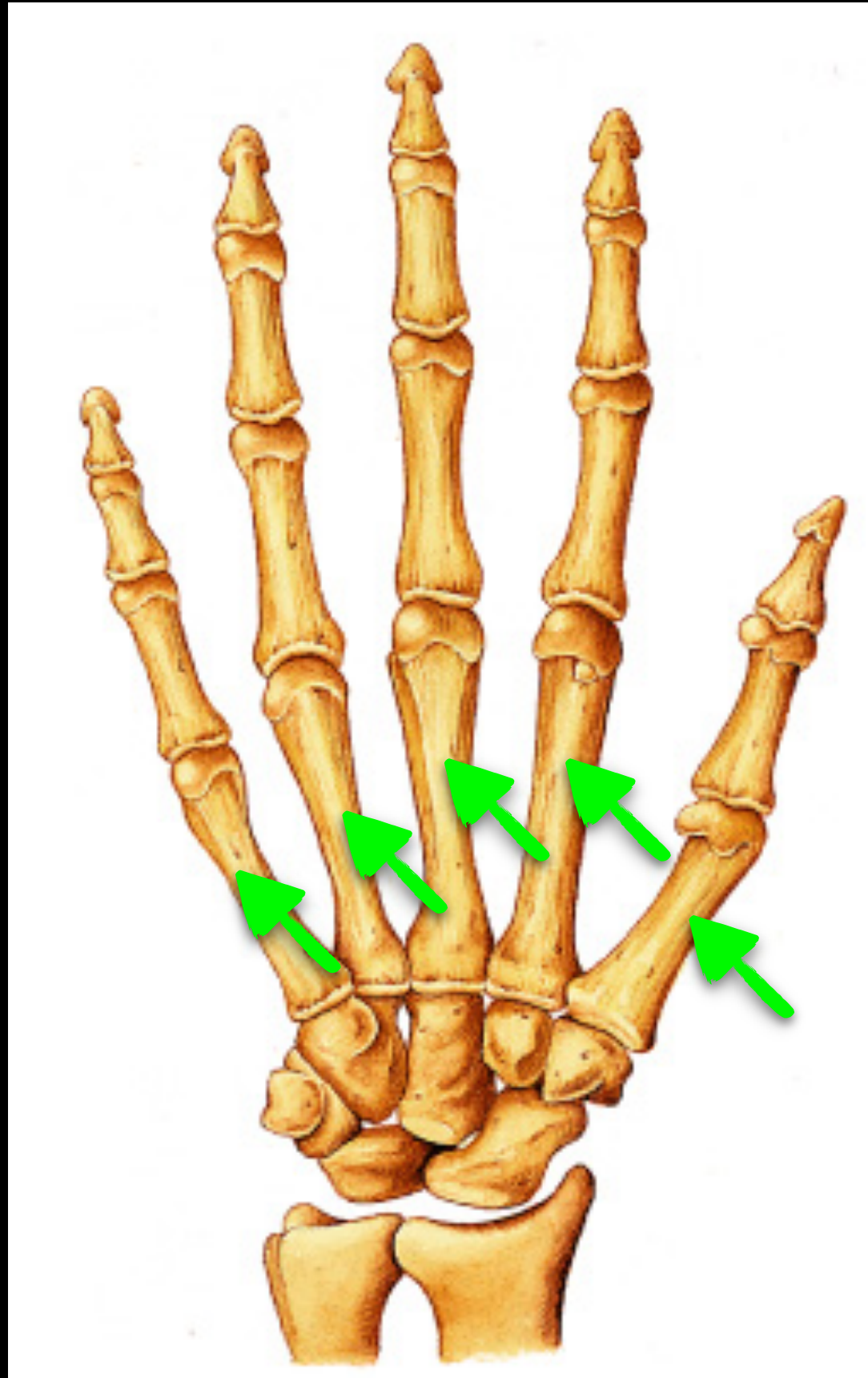

Metacarpals

HAND



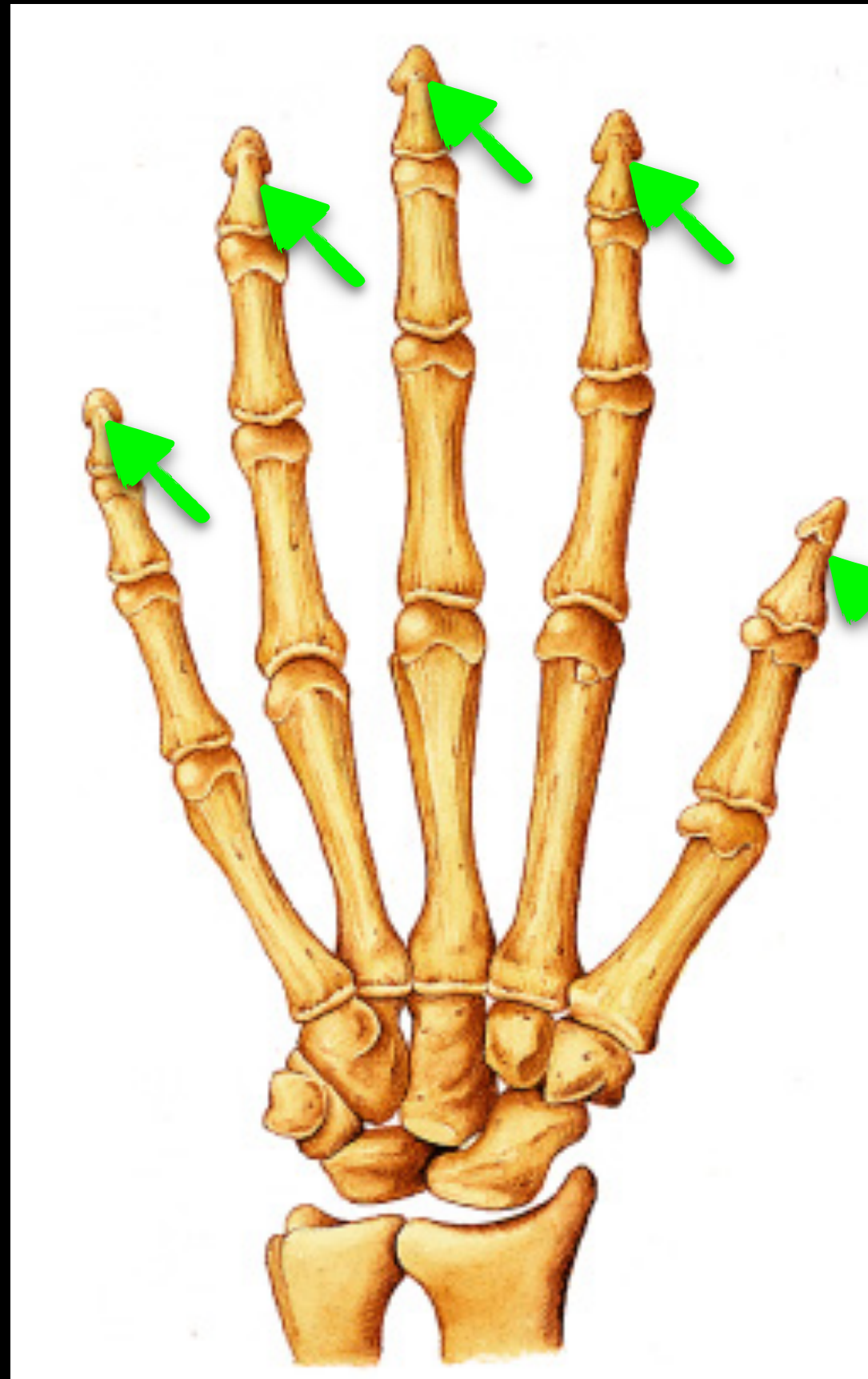

Distal
Phalanges

HAND

Ulna

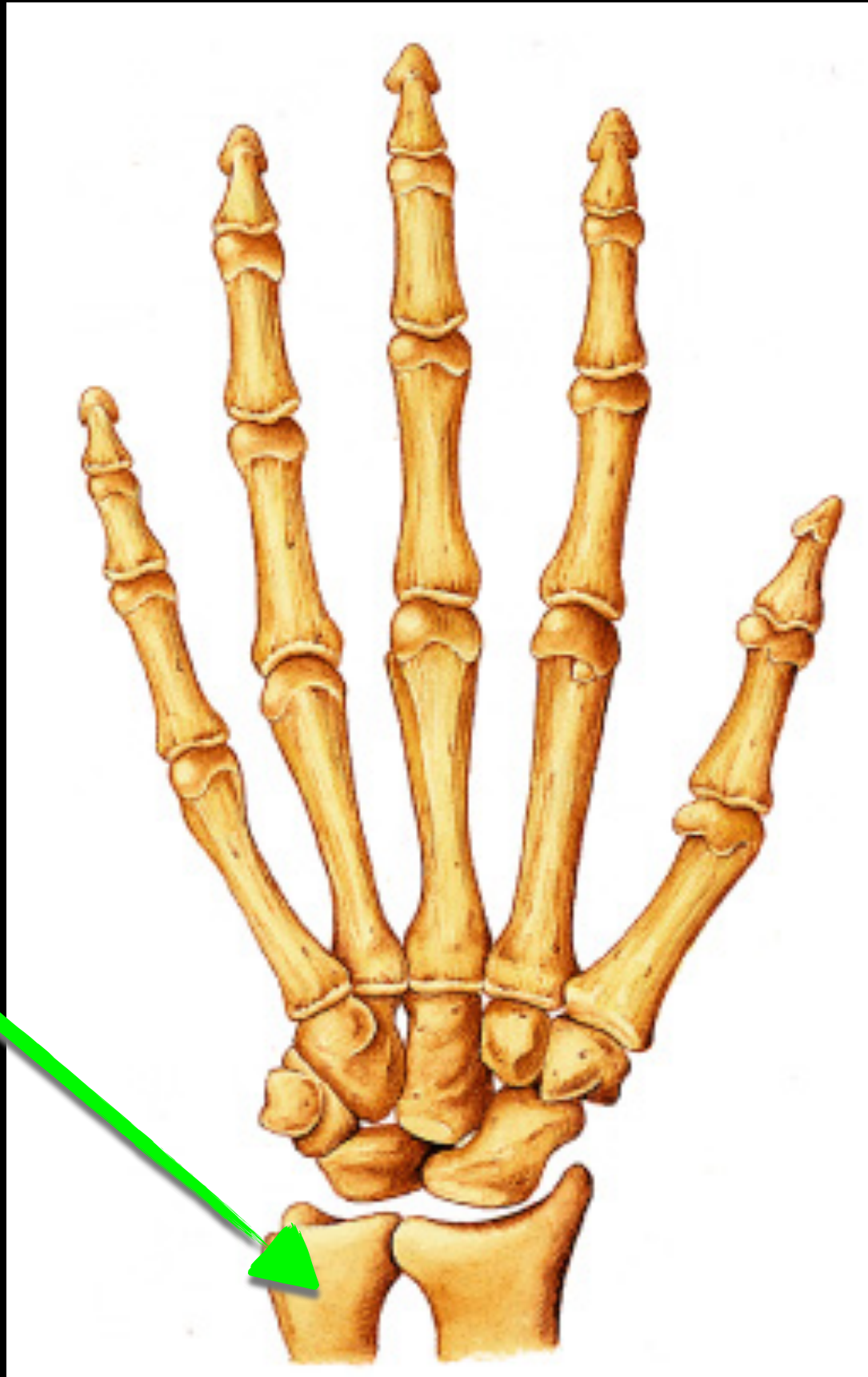

HAND



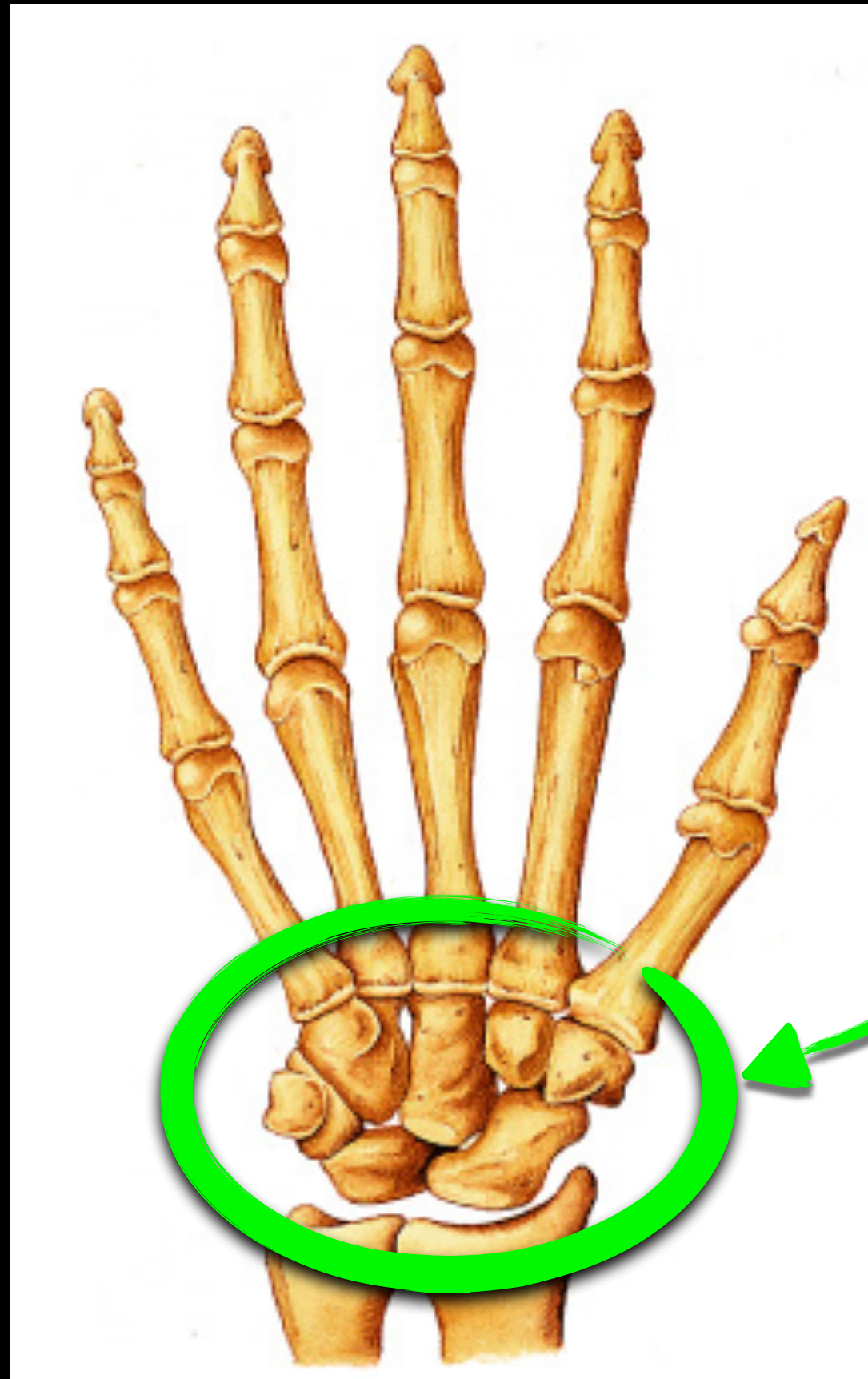

Carpals

HAND



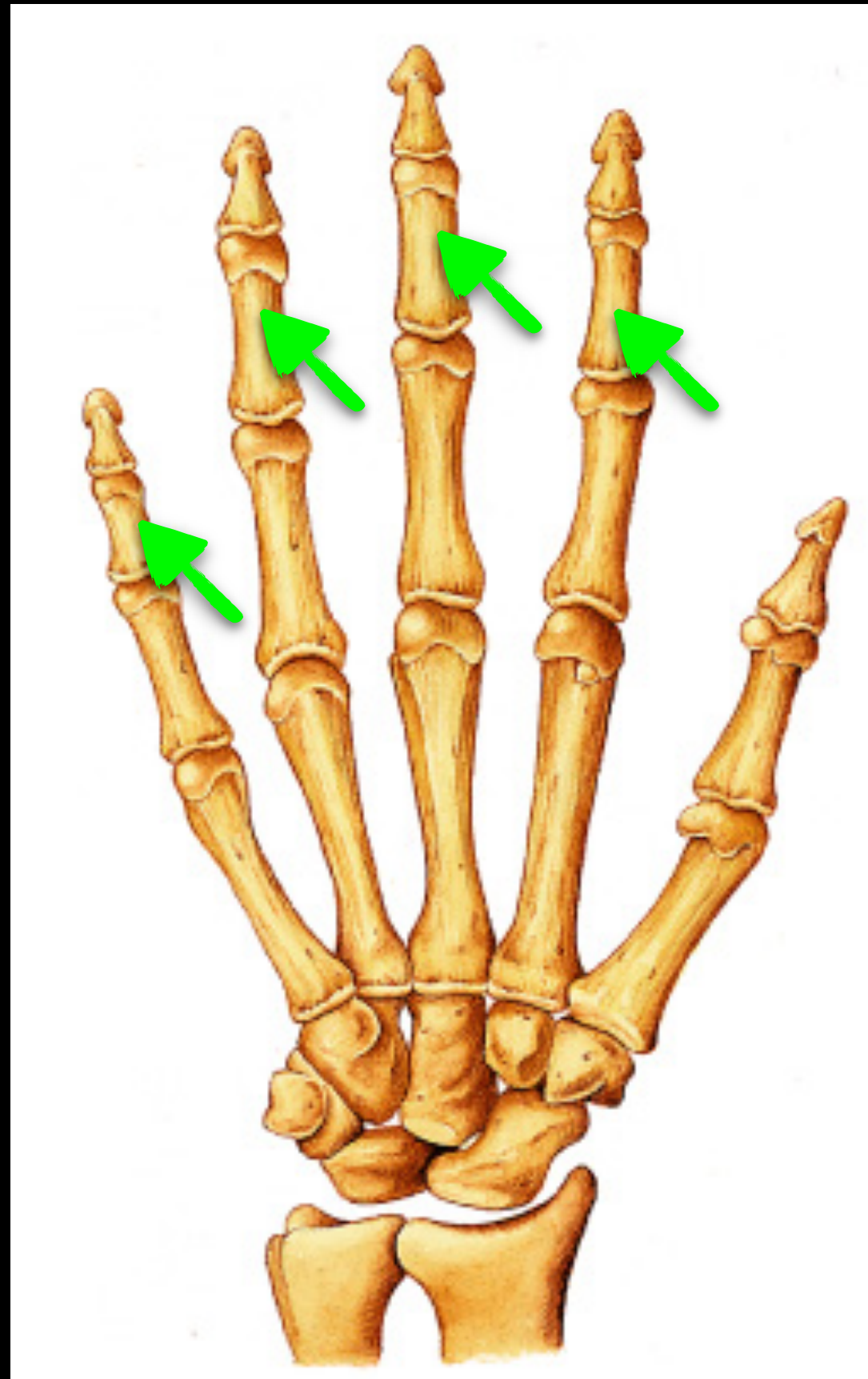

Middle
Phalanges

HAND



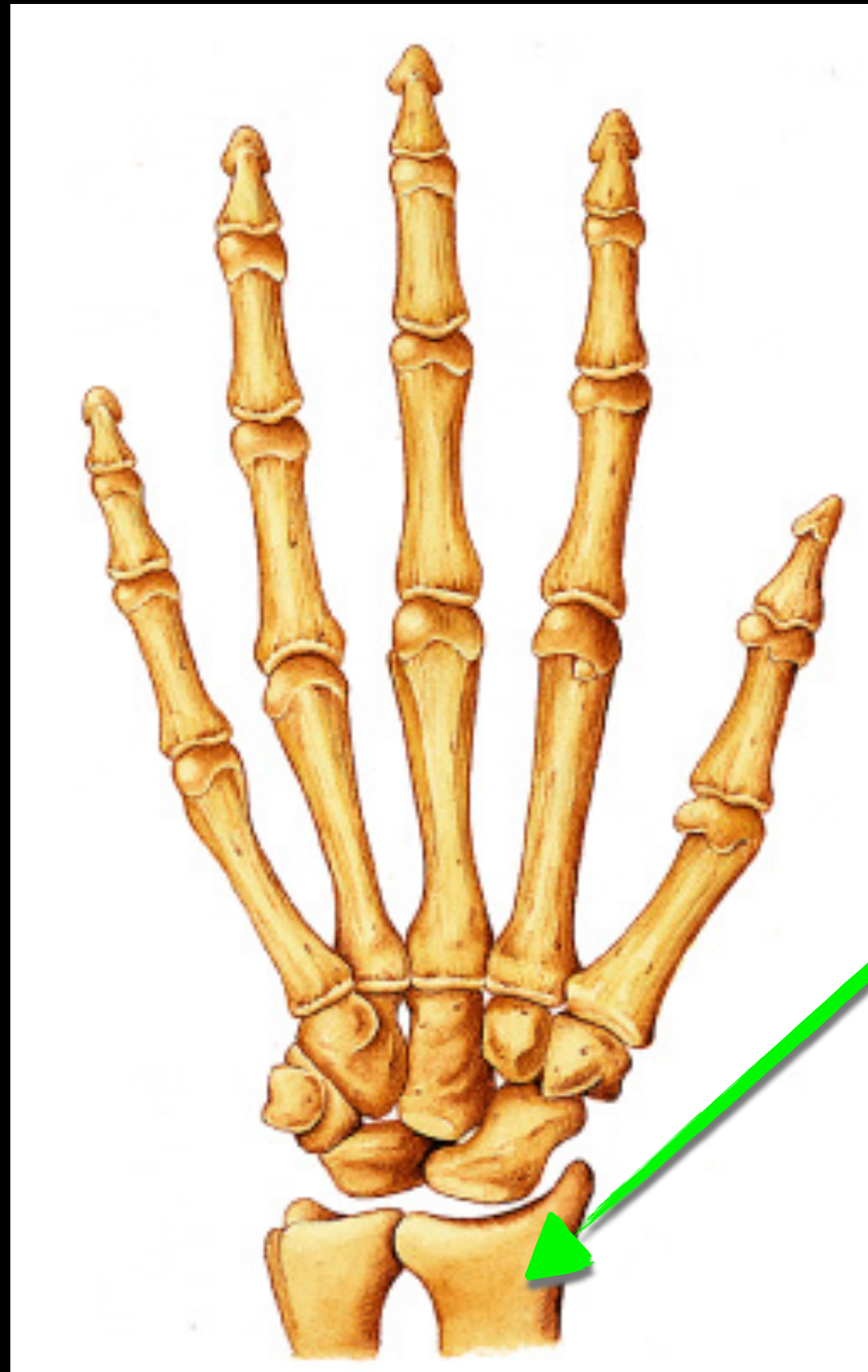

Radius

HAND



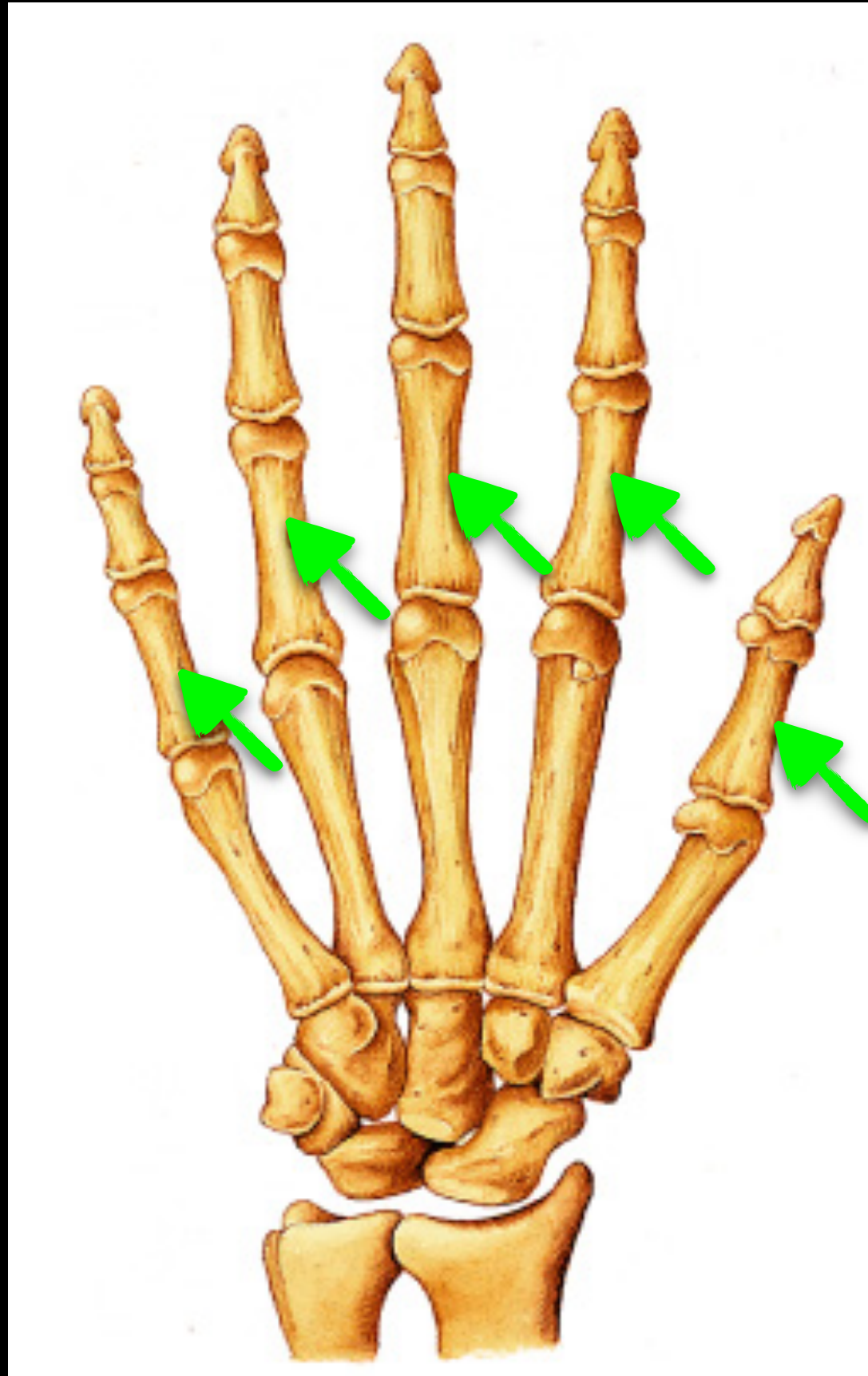

Proximal
Phalanges

The End

